

REVIEW ARTICLE

Beyond fluorodeoxyglucose: Molecular imaging of cancer in precision medicine

Malik E. Juweid MD^{1,2}   | Soud F. Al-Qasem MD¹   | Fadlo R. Khuri MD³   |
 Andrea Gallamini MD⁴   | Philipp Lohmann PhD^{5,6}   |
 Hans-Joachim Ziellenbach Dipl Päd⁷ | Felix M. Mottaghy MD^{5,8,9} 

¹Department of Radiology and Nuclear Medicine, School of Medicine, University of Jordan, Amman, Jordan

²The National Center for Diabetes, Endocrinology, and Genetics, University of Jordan, Amman, Jordan

³Division of Oncology, Department of Internal Medicine, American University of Beirut, Beirut, Lebanon

⁴Research and Innovation Department, Antoine Lacassagne Cancer Center, Nice, France

⁵Department of Nuclear Medicine, University Hospital Aachen, RWTH Aachen University, Aachen, Germany

⁶Medical Imaging Physics (INM-4), Institute of Neuroscience and Medicine, Research Center Juelich, Juelich, Germany

⁷Department of Health and Social Affairs, Hamburg Distance Learning University, Hamburg, Germany

⁸Department of Radiology and Nuclear Medicine, Maastricht University Medical Center, Maastricht, the Netherlands

⁹Center of Integrated Oncology Aachen Bonn Cologne Duesseldorf (CIO ABCD), Cologne, Germany

Correspondence

Malik E. Juweid, Department of Radiology and Nuclear Medicine, University of Jordan Hospital, Queen Rania Street, Al Jubeiha, Amman 11942, Jordan.
 Email: mjuweid@yahoo.com

Abstract

Cancer molecular imaging is the noninvasive visualization of a process unique to or altered in neoplasia, such as proliferation, glucose metabolism, and receptor expression, which is relevant to patient management. Several molecular imaging modalities are now available, including magnetic resonance, optical, and nuclear imaging. Nuclear imaging, particularly using fluorine-18-fluorodeoxyglucose positron emission tomography, is widely used in the staging and response assessment of multiple cancer types. However, at this writing, new nuclear medicine probes, especially positron emission tomography tracers, are increasingly used or are being investigated for cancer evaluation. This review focuses on these probes, their biologic targets, and the applications or potential applications for their use in the assessment of various neoplasms, including both probes available for commercial use—such as somatostatin receptor ligands in neuroendocrine tumors, prostate-specific membrane antigen ligands in prostate cancer, norepinephrine analogs in neural crest tumors like neuroblastoma, and estrogen analogs in breast cancer—and others in clinical development, such as fibroblast-activating protein inhibitors, C-X-C chemokine receptor type 4 ligands, and monoclonal antibodies targeting receptor tyrosine kinases, CD4-positive or CD8-positive tumor-infiltrating lymphocytes, tumor-associated macrophages, and cancer stem cell biomarkers. These developments represent a major step toward the integration of molecular imaging as a powerful tool in precision medicine, with an expectedly significant impact on patient management and outcome.

KEYWORDS

cancer, estrogen receptor, molecular imaging, positron-emission tomography (PET), precision medicine, prostate-specific membrane antigen (PSMA), somatostatin analogs

This is an open access article under the terms of the [Creative Commons Attribution-NonCommercial-NoDerivs](https://creativecommons.org/licenses/by-nc-nd/4.0/) License, which permits use and distribution in any medium, provided the original work is properly cited, the use is non-commercial and no modifications or adaptations are made.

© 2025 The Author(s). CA: A Cancer Journal for Clinicians published by Wiley Periodicals LLC on behalf of American Cancer Society.

INTRODUCTION

Molecular imaging is the *in vivo* visualization, characterization, and quantification of biologic processes at the cellular and molecular levels, with specific probes assessing physiologic and pathologic pathways. Cancer molecular imaging is the noninvasive visualization of processes unique to or altered in neoplasia, such as proliferation, glucose metabolism, and receptor expression, as well as the interaction of tumor cells with their microenvironment.

Available molecular imaging modalities include magnetic resonance imaging (MRI) or magnetic resonance spectroscopy, entailing contrast-mediated or target-mediated alteration of tissue behavior in a magnetic field, hence influencing T2-weighted or T1-weighted signals to reflect specific tissue biology.¹ Optical imaging is another modality that relies on differences in fluorescence, absorption, reflectance, or bioluminescence of tissue or targeting probes as the source of imaging contrast. Optical imaging applications are largely limited to animal studies, cancer research purposes, and, more recently, image-guided surgery.²

At the forefront of cancer molecular imaging is positron emission tomography (PET) and its hybrid imaging counterparts when fused with computed tomography (CT) or MRI (PET/CT and PET/MRI). PET uses positron-emitting radionuclides, such as fluorine-18 (¹⁸F) and gallium-68 (⁶⁸Ga). These radionuclides are used to label large numbers of biologic probes or biomolecules to form compounds known as radioligands or radiotracers. Unlike MRI and optical imaging, PET/CT and, to a lesser extent, PET/MRI are more widely used clinically for cancer molecular imaging, encompassing multiple clinical applications, such as ¹⁸F-fluorodeoxyglucose (FDG) PET (FDG PET).³

This review focuses on diagnostic PET-based molecular imaging approaches beyond FDG PET that are becoming increasingly important in the contemporary evaluation of cancer, such as prostate-specific membrane antigen (PSMA) imaging in prostate cancer. This development is a reflection of the overall shift in paradigm from a *one-size-fits-all* approach to patient-tailored precision medicine. Upcoming molecular probes with a promising role in cancer molecular imaging are also discussed, including those targeting the tumor microenvironment (TME). This review does not cover the myriad applications of FDG PET, which have been discussed in depth elsewhere,⁴ or the role of theranostics in clinical cancer care.

CANCER PET-BASED MOLECULAR IMAGING APPROACHES BEYOND FDG BY THEIR BIOLOGIC TARGET: THE ESTABLISHED PROBES

Over the years, numerous non-FDG nuclear molecular imaging approaches for cancer imaging have been investigated, each of them characterized by their unique biologic targets and clinical settings. Table 1 summarizes the most relevant targets, their radiotracers, and current or potential applications.^{5–16}

Receptor or antigen expression-based imaging

Somatostatin receptor-based imaging

Somatostatin receptors (SSTRs) regulate the proliferation and secretory function of primarily neuroendocrine cells and typically show increased expression in well differentiated neuroendocrine tumors (NETs; grade 1, 2, and 3 with a Ki-67 proliferation index of <3%, 3%–20%, and >20%, respectively) arising from the neural crest. These include carcinoid, pituitary tumors, paraganglioma, pheochromocytoma, medullary thyroid carcinoma, neuroblastoma, and small cell lung cancer. SSTRs are also expressed in other neoplasms, such as meningioma and lymphoma. There are five different SSTR subtypes expressed to varying degrees in the various neoplasms.¹⁷

PET tracers in the form of ⁶⁸Ga and copper-64 (⁶⁴Cu) dodecane tetraacetic acid (DOTA)-labeled somatostatin analogs have become the mainstay for molecular imaging of SSTR-positive tumors.⁵ Widely available SSTR PET ligands are SSTR agonists, which include ⁶⁸Ga-DOTA-octreotide (⁶⁸Ga-DOTATOC), ⁶⁸Ga-DOTA-octreotate (⁶⁸Ga-DOTATATE), and ⁶⁴Cu-DOTATATE. SSTR tracer antagonists are under development, including ⁶⁸Ga-labeled and ¹⁸F-labeled JR11, LM3, and LM4 (Figure 1), which have been shown to outperform ⁶⁸Ga-agonists.^{18,19} Head-to-head comparison studies of different SSTR agonistic and antagonistic tracers have demonstrated significantly better diagnostic performance of antagonists for NETs, primarily because of lower background tracer uptake and a higher target-to-background ratio.^{18,19} For instance, Viswanathan et al. demonstrated that, in 50 patients with gastroenteropancreatic NETs, PET/CT with the SSTR antagonist ⁶⁸Ga-labeled DATA5m-LM4 identified significantly more metastatic lesions (94.28%) versus PET/CT with the SSTR agonist ⁶⁸Ga-DOTA-1-Nal(3)-octreotide (⁶⁸Ga-DOTANOC; 83.46%; *p* < .0001), and the authors reported pooled sensitivities for the staging and restaging settings.¹⁹ ⁶⁸Ga-DATA5m-LM4 was particularly more sensitive than ⁶⁸Ga-DOTANOC in the liver (100% vs. 89.4%, respectively; *p* < 0.0001) and bones (100% vs. 82.9%, respectively; *p* = .005).¹⁹

In the context of well differentiated NETs, SSTR PET (using either combined PET/CT or PET/MRI systems) significantly enhances diagnostic accuracy when combined with conventional imaging over conventional imaging alone.²⁰ It also helps locate the origin of metastatic NETs when the primary tumor is undetectable through standard imaging.^{5,21} For example, a meta-analysis by Graham et al. indicated that, when using ⁶⁸Ga-DOTATOC for NETs, the overall sensitivity and specificity pooled by the authors for the various indications of staging, restaging, and identifying primary lesion were 92% and 82%, respectively.²¹ Those authors also reported an overall management change in about 51% of cases, highlighting the clinical importance of this imaging method in managing these conditions. Consequently, the National Comprehensive Cancer Network (NCCN) clinical practice guidelines recommend the use of SSTR PET for staging, post-therapy evaluation of NETs, and detecting unknown primary NETs.⁵ Furthermore, SSTR PET is essential for determining patient eligibility before SSTR-

TABLE 1 Summary of biologic targets and associated radiotracers in molecular cancer imaging.

Biologic target	Examples of radiotracers	Neoplasm	Applications and potential applications
Somatostatin receptor (SSTR)	⁶⁸ Ga-DOTATATE, ^a ⁶⁸ Ga-DOTATOC, ^{a,b} ⁶⁴ Cu-DOTATATE, ^a ⁶⁸ Ga-NODAGA-JR11	Neuroendocrine tumors (Shah 2021 ⁵)	Diagnosis, initial staging, post-therapy follow-up, evaluation before SSTR radioligand therapy
		Meningioma (Albert 2024 ⁶)	Diagnosis, initial staging, post-therapy response assessment, restaging, selection for SSTR radioligand therapy
Prostate-specific membrane antigen (PSMA)	⁶⁸ Ga-PSMA-11, ^{a,b} ¹⁸ F-rhPSMA-7.3 ^a , ¹⁸ F-DCFPyL ^{a,b}	Prostate cancer (Schaffer 2024 ⁷)	Initial staging, evaluation of biochemical recurrence/persistence, evaluation before PSMA radioligand therapy
Norepinephrine transporter	¹²³ I-MIBG, ^{a,b} ¹²⁴ I-MIBG, ¹⁸ F-MFBG, ¹⁸ F-fluorodopamine, ¹¹ C-HED	Neuroendocrine tumors, primarily neuroblastoma and pheochromocytoma (Shah 2021, ⁵ Taieb 2019, ⁸ Brisse 2011 ⁹)	Diagnosis, initial staging, post-therapy follow-up, evaluation before ¹³¹ I-MIBG radioligand therapy
Estrogen receptor (ER)	¹⁸ F-FES ^a	Breast cancer (Ulander 2023 ¹⁰)	Evaluation of ER expression status, endocrine therapy selection
Cell proliferation	¹⁸ F-FLT, ¹¹ C-thymidine, ¹⁸ F-FMAU	Lymphoma, breast cancer, lung cancer, brain tumors (Minamimoto 2020, ¹¹ Christensen 2021, ¹² Kostakoglu 2015, ¹³ Bashir 2020 ¹⁴)	Post-therapy response assessment, including response to CDK4/CDK6 inhibition therapy
Cell membrane synthesis	¹¹ C-choline, ^a ¹⁸ F-fluorocholine	Prostate cancer (Schaffer 2024 ⁷)	Evaluation of biochemical recurrence
Amino acid metabolism	¹⁸ F-FDOPA, ^{a,b} ¹⁸ F-FACBC, ^{a,b} ¹⁸ F-FET, ¹¹ C-methionine	Glioma, paraganglioma, pheochromocytoma, medullary thyroid carcinoma, and prostate cancer (Schaffer 2024, ⁷ Taieb 2019, ⁸ Law 2019, ¹⁵ Filetti 2019 ¹⁶)	Diagnosis, initial staging, biopsy planning, post-therapy response assessment, evaluation of biochemical recurrence (¹⁸ F-FACBC in prostate cancer)

Abbreviations: ¹¹C, carbon-11; ¹⁸F, fluorine-18; ⁶⁴Cu, copper-64; ⁶⁸Ga, gallium-68; ¹²³I, iodine-123; ¹²⁴I, iodine-124; ¹³¹I, iodine-131; CDK, cyclin-dependent kinase; FACBC, fluorocyclobutane carboxylic acid; FDOPA, fluorodihydroxy phenylalanine; FES, fluoroestradiol; FET, fluoroethyltyrosine; FLT, fluorothymidine; FMAU, fluoromethylarabinofuranosyluracil; HED, hydroxyephedrine; MFBG, metaflurobenzylguanidine; MIBG, meta-iodobenzylguanidine; rhPSMA, radiohybrid prostate-specific membrane antigen.

^aApproved by the US Food and Drug Administration.

^bApproved by the European Medicines Agency.

targeted radioligand therapy (RLT), also known as peptide receptor radionuclide therapy (PRRT), a widely adopted approach for treating metastatic or inoperable differentiated NETs. This recommendation originates from the phase 3 clinical NETTER trial (ClinicalTrials.gov identifier NCT01578239), which demonstrated improved progression-free survival (PFS) and overall survival (OS) among patients with midgut NETs that were positive on SSTR PET who received SSTR RLT (lutetium-177 [¹⁷⁷Lu]-DOTATATE) together with long-acting hormonal therapy versus hormonal therapy alone.²²

In other oncologic settings, SSTR PET also plays multiple important and distinct roles. For de novo and recurrent meningioma, SSTR PET/CT is able to discriminate tumor from tumor-free brain tissue with overall sensitivity and specificity of 90% and 73%, respectively, as demonstrated by Rachinger et al.²³ Moreover, SSTR PET has been identified as complementary to contrast-enhanced MRI, the current imaging gold standard in meningioma diagnosis and treatment planning. In a small cohort of eight patients, SSTR PET used for radiation therapy planning allowed for a reduction in treatment volumes compared with MRI-guided planning. This approach minimized radiation exposure to normal brain

tissue without increasing the risk of local recurrence within 6 months.²⁴ Joint practice guidelines/procedure standards for the diagnostics and therapy of meningioma using SSTR PET have been developed by the European Association of Nuclear Medicine, the European Association of Neurooncology, the PET Task Force of the Response Assessment in Neurooncology Working Group, and the Society of Nuclear Medicine and Molecular Imaging and recommend the use of SSTR PET in initial meningioma staging to confirm the meningioma histology in lesions that appear ambiguous on MRI, in post-therapy response assessment, and in determining RLT eligibility.⁶

In head and neck paragangliomas and pheochromocytomas/paragangliomas with cluster 1A mutations, ⁶⁸Ga-labeled SSTR PET is considered the most sensitive imaging modality, demonstrating a lesion-based detection rate reaching 99% (Figure 2) in the post-therapy setting (the authors did not distinguish between restaging or suspected recurrence), as demonstrated by a prospective study comparing the diagnostic performance of ⁶⁸Ga-DOTATATE with ¹⁸F-FDG among other molecular imaging modalities for the evaluation of cluster 1A pheochromocytoma and paraganglioma.²⁵ With regard to

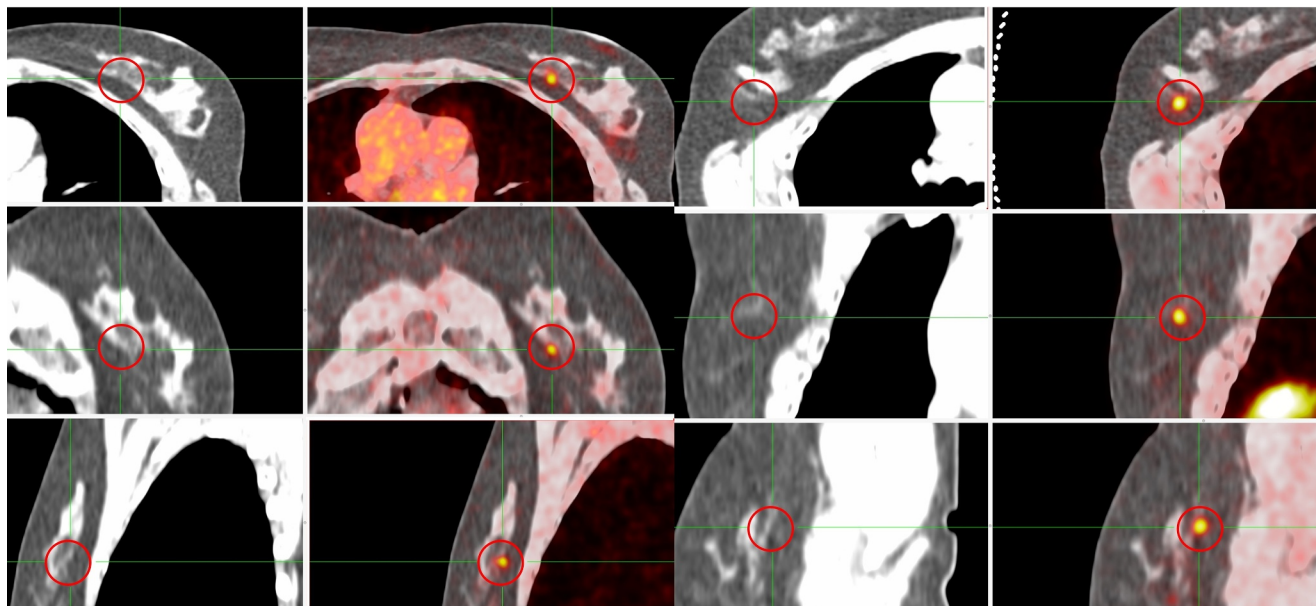

FIGURE 1 ^{68}Ga -DATA5m-LM4 SSTR antagonist PET/CT detects very small histopathologically proven metastases in both breasts (red circles) in a patient with a well-differentiated neuroendocrine tumor of the ileum that are not seen on conventional CT or MRI. ^{68}Ga -DATA5m, gallium-68-labeled (6-pentanoic acid)-6-(amino)methyl-1,4-diazepinetriacetate; CT, computed tomography; MRI, magnetic resonance imaging; PET, positron emission tomography; SSTR, somatostatin receptor.

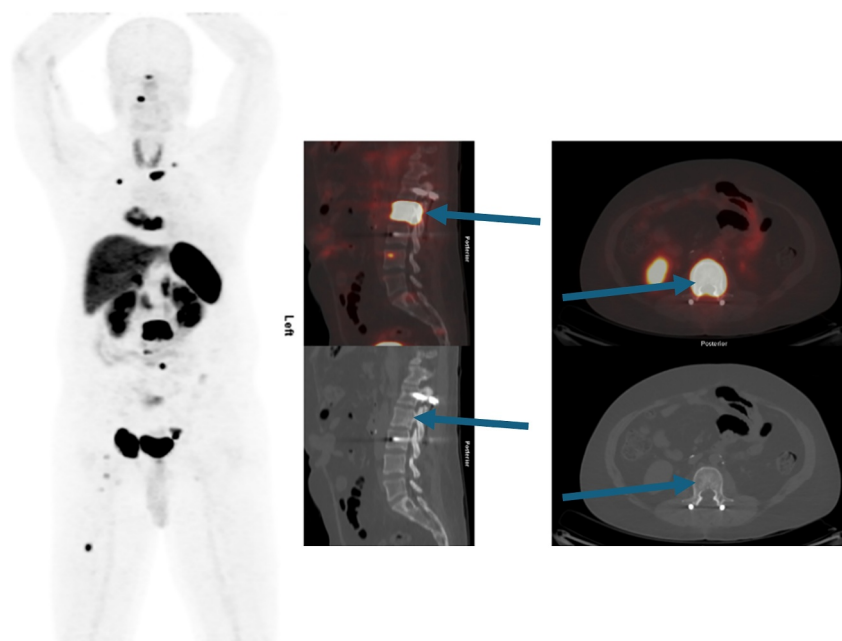

FIGURE 2 Case example of an excised retroperitoneal paraganglioma with metastasis involving several skeletal regions visible on SSTR ligand ^{68}Ga -DOTANOC imaging. This includes an intensely avid L2 vertebral bone marrow lesion (arrow) showing only mild, nonspecific sclerosis on CT but confirmed by MRI to be a metastasis. CT indicates computed tomography; ^{68}Ga -DOTANOC, gallium-68-labeled dodecane tetraacetic acid-1-Nal(3)-octerotide; MRI, magnetic resonance imaging; SSTR, somatostatin receptor.

pretherapy evaluation, another prospective study by Janssen et al. reported that the lesion-based detection rate for sporadic metastatic pheochromocytoma and paraganglioma was 98%.²⁶ Hence it is recommended for adult and pediatric staging and follow-up of sporadic

head and neck paraganglioma, metastatic/multifocal disease, pre-surgical staging when the primary tumor is ≥ 5 cm and, notably, in disease detection screening in asymptomatic succinate dehydrogenase (SDH) mutation carriers.^{5,8} In the setting of medullary thyroid

cancer, the NCCN recommends the use of ^{68}Ga -DOTATATE: (1) for staging in patients with a high tumor burden, (2) in cases characterized by a calcitonin plasma level >400 pg/mL, (3) in the presence of a high carcinoembryonic antigen level, and (4) when there is evidence of biochemical recurrence.²⁷

^{68}Ga -DOTATATE and ^{68}Ga -DOTANOC PET have also shown potential utility in prostate cancer that has neuroendocrine differentiation, with high uptake of these tracers indicating a poor prognosis.²⁸ The degree of SSTR PET uptake in these tumors can also be used to determine eligibility for SSTR RLT, which has already been attempted a few times in the literature.²⁹

^{68}Ga -DOTA SSTR PET has been identified as more sensitive on a per-lesion basis than conventional norepinephrine-based imaging (see below) for the evaluation of neuroblastoma with suspected metastasis.^{30,31} Its potential lies particularly in meta-iodo-benzyl-guanidine (MIBG)-negative, relapsed or refractory disease.³² Finally, ^{68}Ga -DOTATATE PET may also be useful in pituitary tumors, differentiating postsurgical scar from disease recurrence, and for RLT planning.³³

PSMA-based imaging

PSMA is a transmembrane protein expressed by prostatic tissue and proven to be an excellent biologic target for molecular imaging of prostate cancer. Current probes specific to PSMA are inhibitor peptides that bind to the extracellular domain of the antigen and are labeled with positron-emitting radionuclides, such as the US Food and Drug Administration (FDA)-approved ^{68}Ga -PSMA-11, ^{18}F -radiohybrid (rh)PSMA-7.3, and ^{18}F -DCFPyL as well as others not yet FDA-approved.^{34,35} Both ^{68}Ga -PSMA-11 and ^{18}F -DCFPyL are also approved by the European Medicines Agency.

The clinical value of PSMA-targeting PET in the diagnosis and management of prostate cancer has been thoroughly investigated, leading to the incorporation of this imaging modality into updated clinical guidelines on prostate cancer management, including the European Association of Urology–European Association of Nuclear Medicine–European Society for Radiotherapy and Oncology–European Society of Urogenital Radiology–International Society of Urological Pathology–International Society of Geriatric Oncology guidelines and the NCCN guidelines.^{7,36–38} PSMA PET/CT is now used in the routine initial staging of prostate cancer in patients with unfavorable intermediate-risk features (Gleason score $4 + 3$, prostate-specific antigen [PSA] $10\text{--}20$ ng/mL, and/or T2b–T2c clinical stage) or high-risk features (Gleason score $\geq 4 + 4$, PSA >20 ng/mL, and/or T3–T4 clinical stage).⁷ In the randomized controlled proPSMA trial (Australian New Zealand Clinical Trials Registry number ANZCTR12617000005358), greater diagnostic accuracy was reported in the staging of high-risk prostate cancer by PSMA PET/CT using ^{68}Ga -PSMA-11 compared with the traditional combination of CT and technetium-99 isomer ($^{99\text{m}}\text{Tc}$)-diphosphonate bone scan, such as $^{99\text{m}}\text{Tc}$ -methylene diphosphonate or MDP (area under the receiver operating characteristic curve [AUC], 92% [95% confidence

interval (CI), 88%–95%] vs. 65% [95% CI, 60%–69%]).³⁹ The few studies that compared the diagnostic performances of the different PSMA-targeting PET tracers (i.e., ^{68}Ga -PSMA-11, ^{18}F -rhPSMA-7.3, and ^{18}F -DCFPyL) demonstrated that they are comparable for initial diagnosis and biochemical recurrence of prostate cancer.^{40–42}

PSMA PET/CT and multiparametric MRI of the pelvis are likely to be complementary for locoregional (tumor [T] and lymph node [N]) staging. In a meta-analysis by Ma et al., staging PSMA PET/CT pooling different tracers together (i.e., ^{68}Ga -PSMA-11, ^{68}Ga -PSMA-617, ^{18}F -PSMA-1007, and ^{18}F -DCFPyL) was more sensitive for primary lesion and lymph node detection (90% vs. 84% and 67% vs. 36%, respectively), whereas multiparametric MRI was more sensitive for seminal vesicle involvement and extracapsular extension (60% vs. 51% and 66% vs. 59%, respectively).⁴³ Staging PSMA PET/CT using ^{18}F -PSMA-1007 was also compared with whole-body MRI for the detection of distant metastasis in a clinical trial by Anttinen et al. and was found to outperform MRI in sensitivity for bone (100% vs. 69%, respectively) and soft tissue lesions (82% vs. 73%).⁴⁴ In light of the very high overall accuracy in cancer staging with PSMA PET, the few retrospective studies comparing PSMA PET with conventional MRI staging indicated improved survival using the former.^{45,46} No data from prospective randomized studies are available to assess the influence of staging PSMA PET on survival, but several clinical trials are ongoing to address this question (e.g., ClinicalTrials.gov identifiers NCT04175431, NCT05000827, and NCT06003556).

Another important role is played by PSMA PET/CT in the follow-up of patients with prostatic cancer after potentially curative prostate cancer treatment. In this regard, PSMA PET is valuable in tumor localization in case of biochemical recurrence (defined as PSA rise >2 ng/mL above nadir after radiotherapy and an increase in PSA to ≥ 0.2 ng/mL confirmed by a second PSA level >0.2 ng/mL after prostatectomy with PSA measured at 6–13 weeks postsurgery) or in case of biochemical persistence (defined as a persistently elevated PSA ≥ 0.1 ng/mL more than 6 weeks after prostatectomy).⁷ Figure 3 shows an example of a patient who had biochemical recurrence with a metastatic bone lesion best appreciated on PSMA PET/CT.

The pooled sensitivity and specificity of PSMA PET/CT using different PSMA radiotracers for biochemical recurrence has been 84% and 97%, respectively, based on a meta-analysis by Jeet et al.,⁴⁷ with PSMA PET/CT detecting locoregional and distant disease in up to 70% of patients with castration-resistant prostate cancer who were negative on conventional imaging.⁴⁸ With regard to the sensitivity for distant metastasis in the setting of biochemical recurrence, PSMA PET/CT using ^{68}Ga -PSMA-11 proved superior to whole-body MRI with an AUC of 90% (95% CI, 85%–95%) versus 67% (95% CI, 54%–80%), as reported by Emmett et al.⁴⁹

Madan and colleagues' group raised a crucial question about whether the earlier detection of disease sites using PSMA PET/CT—and the subsequent more aggressive treatment based solely on positive findings from this imaging tool—actually leads to improved patient outcomes compared with treatment decisions based on conventional imaging alone.⁵⁰ This is being prospectively evaluated in ongoing clinical trials (e.g., ClinicalTrials.gov identifier NCT05919329).

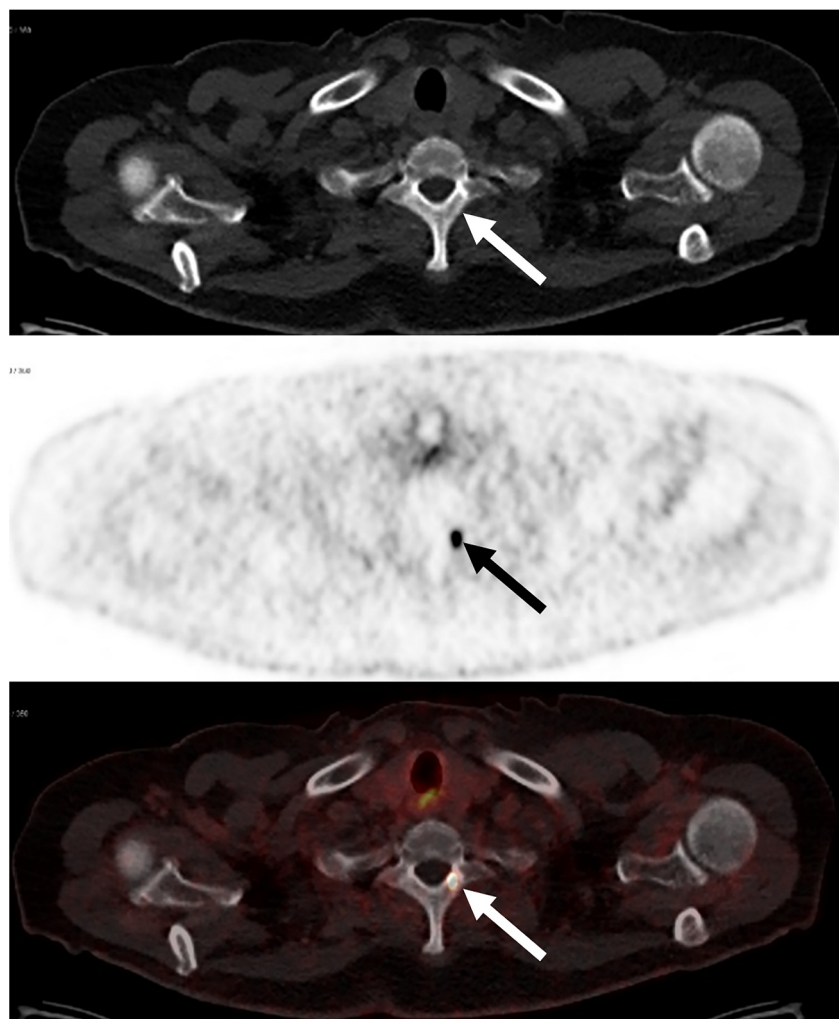

FIGURE 3 Example of a patient with biochemical prostate cancer recurrence (PSA, 0.25 ng/mL) with a solitary, metastatic, T1 vertebral bone lesion (arrows) best appreciated on PSMA PET. PET indicates positron emission tomography; PSA, prostate-specific antigen; PSMA, prostate-specific membrane antigen.

Another important application of PSMA PET/CT is assessing eligibility before RLT with ^{177}Lu -PSMA-617 for metastatic castration-resistant prostate cancer, a new treatment recently approved by the FDA after the phase 3 VISION trial (ClinicalTrials.gov identifier NCT03511664) demonstrated that ^{177}Lu -PSMA-617 prolonged PFS and OS when added to standard-of-care management of these patients.^{7,51}

Additional applications of PSMA PET that are not yet part of the routine management of prostate cancer include its use for radiotherapy planning.⁵² In a clinical trial by Armstrong et al., PSMA PET using ^{68}Ga -PSMA-11 changed management in 45% of patients before salvage radiotherapy for biochemical recurrence compared with a 22% change in those who did not undergo PSMA PET ($p = .002$).⁵³ Zamboglou et al. retrospectively demonstrated the ability of PSMA PET-guided salvage radiotherapy to improve biochemical recurrence-free survival versus radiotherapy not informed by PSMA PET ($p = .01$).⁵⁴ Prospective studies assessing the survival impact of using PSMA PET in this setting are needed. PSMA PET may also be used for

response assessment after systemic treatment for metastatic prostate cancer.⁵⁵

In the United States, Australia, and most of Europe, PSMA PET and other forms of molecular prostate cancer imaging, such as ^{18}F -fluciclovine PET (see below), are accessible for routine clinical use. However, PET in general is not readily accessible in many developing countries, unlike traditional gamma cameras that can be used to image $^{99\text{m}}\text{Tc}$ -based tracers. To meet the demand for molecular prostate cancer imaging in regions with limited access to PET devices or tracers, the single-photon emission CT (SPECT) tracer $^{99\text{m}}\text{Tc}$ -PSMA has been developed, and a few retrospective studies have compared the performance of $^{99\text{m}}\text{Tc}$ -PSMA SPECT/CT and ^{68}Ga -PSMA PET/CT for prostate cancer diagnosis, recurrence, or restaging. Available data suggest that they are comparable in the detection of lesions ≥ 1 cm and at PSA levels ≥ 2 ng/mL, thus providing a potentially cheaper and more accessible form of valuable PSMA-based imaging for countries and peoples that need it.^{56–59}

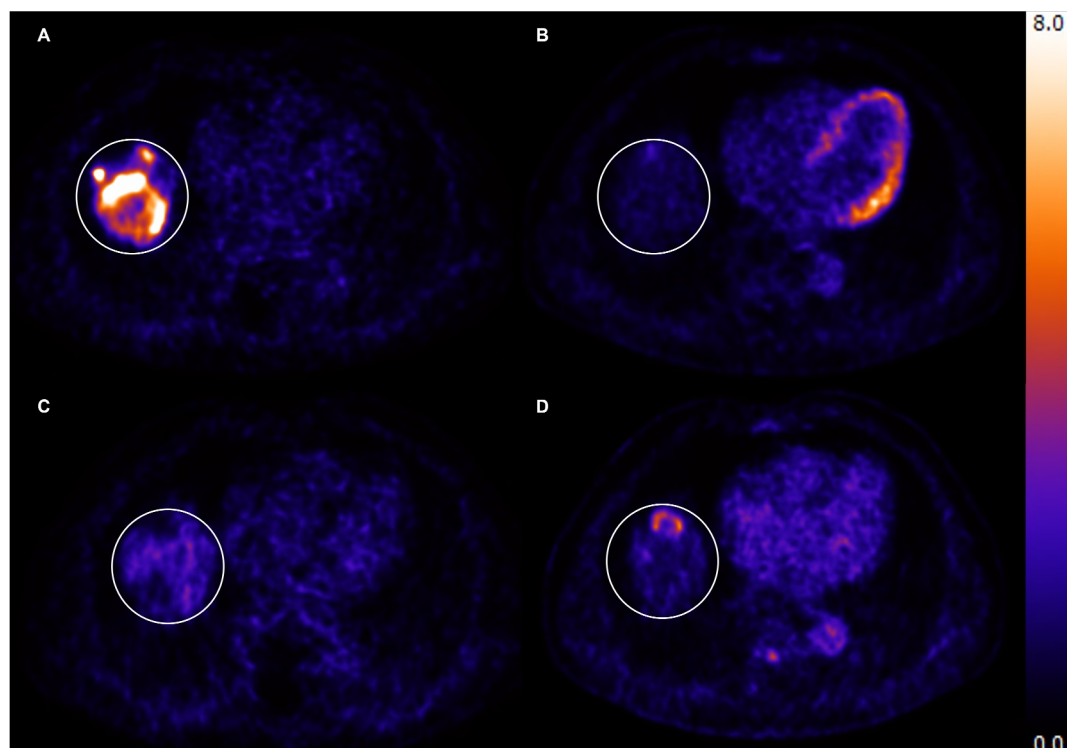

FIGURE 4 (A) Baseline, axial PSMA PET slice through the lower chest and upper abdomen in a patient with CRPC revealing hepatic metastases with uptake greater than normal liver (white circle). (B) Baseline axial FDG PET slice showing negligible FDG uptake in the same liver metastases (white circle) with intense PSMA uptake. (C) After three RLT cycles, the PSA level dropped from approximately 76 ng/mL to approximately 30 ng/mL, and a fourth RLT cycle was given followed by a PSMA scan that revealed a good imaging response in the liver metastases (white circle), with other liver, bone, and lymph node metastases following a similar pattern, resulting in the administration of a fifth RLT cycle. (D) Because of a rising PSA level before the fifth RLT cycle, which was discordant with the good imaging response on PSMA PET, FDG PET was performed to assess for disease dedifferentiation. The FDG PET scan shows increased FDG uptake in the same region of liver metastases (white circle) as well as other metastases (not shown) that were negative on follow-up PSMA, indicating disease dedifferentiation. CRPC indicates castration-resistant prostate cancer; CT, computed tomography; FDG, fluorodeoxyglucose; MRI, magnetic resonance imaging; PET, positron emission tomography; PSA, prostate-specific antigen; PSMA, prostate-specific membrane antigen; RLT, radioligand therapy.

Our patient coauthor (H.J.Z.) provides an interesting perspective regarding the use of PSMA PET in prostate cancer. He has castration-resistant prostate cancer metastatic to the liver, bone, and lymph nodes and underwent a baseline ^{68}Ga -PSMA PET scan to assess PSMA uptake before administering ^{177}Lu -PSMA RLT. All lesions had higher tracer uptake than the normal liver, deeming him eligible for treatment, and he subsequently underwent three cycles of RLT with a good response (PSA decreased from approximately 76 ng/mL at baseline to approximately 30 ng/mL after the three cycles). A fourth RLT cycle was then given followed by a PSMA PET scan about 3 weeks thereafter showing a good imaging response, and a fifth cycle was then administered. However, it was observed that the PSA level actually increased to approximately 65 ng/mL before the fifth cycle. This discordance between the good imaging response and the rising PSA level was later investigated by performing an FDG PET scan to determine whether there might have been a prostate cancer cell dedifferentiation resulting in a more aggressive disease course with negative PSMA but positive FDG.⁶⁰ Indeed, the FDG PET scan performed 2 weeks after the fifth cycle showed increased FDG uptake in the PSMA-negative metastatic lesions, including the liver lesions, with further rise in PSA to

approximately 102 ng/mL, indicating increased cancer aggressiveness/dedifferentiation and the need to adjust treatment (Figure 4). He states the following: "I, the patient H.J.Z., am appreciative of the fact that molecular imaging using two different radiotracers in my case contributed to the individualization of my management. I found the PSMA and FDG PET scans easy to undergo without any side effects or significant inconvenience. I also had no concerns regarding the radiation dose delivered from these tests, which is trivial compared to the radiation dose I received from radioligand therapy and is justified considering the benefit-to-risk ratio."

Despite the name, PSMA is not a specific biomarker for malignant or benign prostate tissue, and its expression has been demonstrated in several tumor types in which PSMA PET has exhibited potential clinical value. PSMA PET using ^{68}Ga -PSMA-11 has shown potential in the diagnosis and prognosis of glioma and glioblastoma, particularly in distinguishing low-grade from high-grade glioma, with higher PSMA avidity in the latter.³⁵ For example, a study that compared pretherapy PSMA PET with FDG PET in distinguishing low-grade from high-grade glioma, Liu et al. found that PSMA PET with ^{68}Ga -PSMA-617 was superior, with an AUC of 0.96 versus 0.79

for FDG.⁶¹ PSMA PET has also been shown to be useful in the diagnostic evaluation of salivary gland tumors, renal cell carcinoma, and thyroid carcinoma.^{62–64}

A relatively recent advancement in radiotherapy is the development of biology-guided radiotherapy enabled by the RefleXion X1 radiotherapy system, which has opened a new avenue for the use of PET tracers for the real-time, tracer signal-guided administration of ionizing radiation. Rather than guidance by anatomic imaging alone, biology-guided radiotherapy allows radiotherapy dose delivery directly to PET-avid tumor tissue because the PET tracer signals are detected with dose adjustments made in real time, accounting for target movement and sparing normal tissue.⁶⁵ It has been demonstrated that this novel technology is effective, and it has been approved by the FDA for use in primary or metastatic lung and bone tumors using ¹⁸F-FDG PET/CT.⁶⁶ Preliminary studies have also demonstrated feasibility in its use with PSMA PET/CT in the treatment of prostate cancer⁶⁷ and renal cell carcinoma.⁶⁸

Norepinephrine transporter-based imaging

The noradrenaline (norepinephrine) transporter (NAT) is a transmembrane protein responsible for synaptic terminal transportation of endogenous norepinephrine in neurons and adrenal chromaffin cells. Like the SSTRs, NATs are expressed by cells of neuroendocrine origin and are optimal targets for molecular imaging using radio-labeled norepinephrine analogs.

The most common radioligand/analog for NAT imaging is radioiodine-labeled MIBG in the form of the SPECT tracers iodine-123 [¹²³I]-MIBG and ¹³¹I-MIBG. However, MIBG imaging can also be done using the PET tracer ¹²⁴I-MIBG. This tracer has shown a greater lesion detection rate compared with SPECT tracers when performed in children who have relapsed neuroblastoma, with ¹²⁴I-MIBG detecting lesions throughout the body that were undetected by ¹²³I-MIBG SPECT/CT, but its routine clinical use in place of the more accessible SPECT tracers needs further justification.⁶⁹

For neuroblastoma, ¹²³I-MIBG SPECT remains the first-line imaging agent for staging and follow-up imaging, despite the good performance of SSTR PET in this setting.⁹ In contrast, the diagnostic performance of MIBG SPECT for nonsporadic pheochromocytoma and paraganglioma is less satisfactory as opposed to sporadic pheochromocytoma, in which it has an estimated sensitivity of 83%–100% and specificity of 95%–100%.⁸

Outside the realm of radioiodine-labeled tracers, ¹⁸F-metafluorobenzylguanidine, carbon-11 (¹¹C)-hydroxyephedrine, and ¹⁸F-fluorodopamine are PET tracers that target the norepinephrine transporter and show potential to outperform MIBG SPECT in the pretherapy and post-therapy evaluation of neuroblastoma and/or pheochromocytoma and paraganglioma.^{70,71} Their clinical use, however, has been limited by the short half-life of ¹¹C and ¹⁸F, hampering delayed imaging, complex labeling procedures, and radionuclide distribution challenges. Furthermore, it is not clear whether the superiority of these tracers over MIBG SPECT is caused by the use of PET

technology or by the superior characteristics of these ligands. A head-to-head comparison between these tracers and ¹²⁴I MIBG would likely address this issue.

Estrogen receptor-based imaging

Estrogen receptors (ERs) are intracellular mediators targeted by the hormone estrogen that are highly expressed in the most common forms of breast cancer. Therefore, ERs are prime targets for the molecular imaging and noninvasive evaluation of breast cancer using the ¹⁸F-labeled PET tracer fluoroestradiol (¹⁸F-FES).

Accepted applications of ¹⁸F-FES include: (1) assessing ER status in lesions that are difficult to biopsy or when biopsy is nondiagnostic, resulting in a pooled sensitivity and specificity in the pretherapy setting of 82% and 95%, respectively, as demonstrated by Evangelista et al.⁷²; (2) at diagnosis or after progression of metastatic disease to guide antiestrogen therapy, thanks to its ability to evaluate biomarker expression in all metastatic lesions with greater safety profile compared with tissue biopsy; and (3) to solve clinical dilemmas arising with other imaging modalities, including FDG PET, showing equivocal or inconclusive findings, provided that the ¹⁸F-FES PET results could lead to treatment modification.¹⁰ Furthermore, its diagnostic performance in the staging of ER-positive breast cancer was identified as comparable to, if not better than, the standard of care with FDG PET/CT.⁷³

¹⁸F-FES PET is particularly useful in patients with known invasive lobular breast cancer, in which substantial numbers of metastatic lesions are not FDG-avid.⁷⁴ In one head-to-head comparison study by Ulaner et al. in seven patients, staging ¹⁸F-FES PET detected more metastatic invasive lobular breast cancer bone lesions than FDG PET (254 ¹⁸F-FES-avid lesions vs. 111 ¹⁸F-FDG-avid lesions) and showed overall greater uptake within disease sites. However, in one patient, liver metastases were evident on FDG PET but not on ¹⁸F-FES PET.⁷⁵ It has been demonstrated that FDG PET and ¹⁸F-FES PET successfully complement each other in the setting of metastatic invasive lobular breast cancer. In one study involving 20 patients who underwent imaging with both tracers, ¹⁸F-FES PET was identified as more sensitive than FDG PET in the detection of bone metastases (43 vs. 37 of 53 skeletal anatomic regions involved with superior detection of bone metastasis in nine versus four patients; $p = .05$); whereas FDG PET was more sensitive in the detection of nonbone metastases (57 vs. 37 lesions; $p < .001$).⁷⁶ The inferiority of ¹⁸F-FES PET in the liver because of its high physiologic uptake was demonstrated by Boers et al., who observed that ¹⁸F-FES PET had only 18% sensitivity when using visual assessment alone.⁷⁷ Taken together, these results suggest that both ¹⁸F-FES PET and FDG PET should be performed in the evaluation of metastatic invasive lobular breast cancer.⁷⁶

Finally, in the setting of ER-positive brain metastasis, ¹⁸F-FES PET may play an adjunct role for radiotherapy response assessment, distinguishing normal from recurrent or residual disease from radiotherapy sequelae.⁷⁸

Beyond breast cancer, potential uses of ^{18}F -FES PET that have been evaluated include the diagnosis, prognostication, and therapy response assessment of endometrial and ovarian cancers.^{79–82} When used with FDG PET/CT, ^{18}F -FES PET may have a role in distinguishing benign from malignant uterine tumors.⁸² Moreover, in a prospective study by Yamada et al., low ^{18}F -FES uptake of the primary tumor in patients with endometrial cancer at staging was strongly predictive of lymph node metastasis and was an independent predictor of poor PFS and OS.⁷⁹ Furthermore, Roze et al. demonstrated in a small cohort of six patients that ^{18}F -FES PET/CT potentially could be used to determine eligibility of patients with granulosa cell tumors of the ovary for hormonal therapy and to predict treatment response.⁸⁰

Proliferation-based molecular imaging

Cell proliferation is another hallmark of cancer and has been successfully imaged *in vivo* by tracking cell nucleoside metabolism and DNA synthesis. The most studied proliferation tracer is ^{18}F -fluorothymidine (FLT), mostly used for therapy response assessment.^{11–14,83,84} Other agents that have been used include ^{11}C -labeled thymidine analogs and ^{18}F -fluoromethylarabinofuranosyluracil.^{85,86}

The potential role of FLT PET lies in therapy response assessment for cancer, including B-cell lymphoma,¹¹ head and neck squamous cell carcinoma,⁸³ mesothelioma,⁸⁴ lung cancer,¹² and breast cancer,¹³ as well as in the evaluation of brain tumors.¹⁴ Minamimoto et al. demonstrated that, in patients with diffuse large B-cell lymphoma who received either rituximab, cyclophosphamide, doxorubicin, vincristine, and prednisone or rituximab, etoposide, prednisone, vincristine, cyclophosphamide, and doxorubicin, interim FLT PET/CT performed after two cycles of chemoimmunotherapy was a superior independent predictor of outcome compared with interim FDG PET/CT performed in the same patients.¹¹ Christensen et al. found added value in the use FLT PET/CT for the diagnosis of lung cancer relapse postradiotherapy, distinguishing it from benign radiation sequelae with greater specificity than FDG PET/CT.¹² In addition, FLT PET/CT has potential use in the planning and monitoring of radiotherapy to minimize bone marrow toxicity by evaluating baseline FLT bone marrow uptake and radiotherapy-induced uptake changes.^{87,88}

Unfortunately, FLT has not been adopted for routine use because of its scarce availability and lack of approval by the FDA at the time of this writing. This has also likely hindered clinical research on its use in cancer assessment; therefore, and it has not yet been officially incorporated into cancer management guidelines. Moreover, it has not been demonstrated that FLT is consistently superior or of added value to FDG in disease staging of lymphoma, breast cancer, lung cancer, and other cancers and thus cannot be recommended for cancer staging.^{89–91} However, it could be used to assess response to cyclin-dependent kinase 4 and 6 inhibition therapy in various cancers, such as breast cancer and mantle cell lymphoma.^{92,93} In fact, this was tested in a clinical trial in patients with mantle cell

lymphoma⁹⁴ and is currently under investigation in patients with breast cancer (ClinicalTrials.gov identifier NCT02608216).

Cell membrane synthesis-based molecular imaging

Along with an increased proliferation rate, an elevated rate of cell membrane synthesis accompanied by an increased metabolism of its phospholipid components, such as choline, is a hallmark of neoplasms. Molecular imaging of cell membrane synthesis is predominantly based on the labeling of choline with ^{11}C or ^{18}F radionuclides. However, ^{18}F -fluorocholine is preferred because it overcomes the logistical challenges associated with the short physical half-life of ^{11}C of only 20 minutes.

Both ^{11}C -choline and ^{18}F -fluorocholine have established roles in the evaluation of prostate cancer, including in the setting of biochemical recurrence.⁷ However, the use of choline PET seems limited primarily by its reduced sensitivity for small regional lymph node detection,⁹⁵ and its use is controversial when PSA values are <1 ng/mL.^{96–98} Accordingly, choline PET, even using ^{18}F -fluorocholine, has been almost completely replaced by PSMA PET because of the overall higher sensitivity and detection rate of the latter in the setting of biochemical recurrence, as demonstrated in randomized clinical trials comparing both tracers.^{99,100} Consequently, choline PET is arguably reserved for the evaluation of biochemical recurrence only when PSMA PET is unavailable.⁷

^{18}F -fluorocholine PET has potential application in the setting of intrahepatic well differentiated hepatocellular carcinoma (HCC) in pretreatment and post-treatment settings in part because of its relatively low liver uptake.^{101,102}

Amino acid-based molecular imaging

A few amino acids (AAs) have been radiolabeled over the years for the purpose of molecular imaging of AA metabolism in specific cancer types, based on the upregulation of AA transport and the consequent increased AA uptake compared with normal tissue. Examples of AAs labeled with positron emitters include ^{11}C -methionine (^{11}C -MET), ^{18}F -fluoroethyltyrosine (^{18}F -FET), ^{18}F -fluorodihydroxyphenylalanine (^{18}F -FDOPA) and ^{18}F -fluorocyclobutanecarboxylic acid (^{18}F -FACBC; also known as ^{18}F -fluciclovine or Axumin [Blue Earth Diagnostics]). An example of an AA tracer available for SPECT imaging is ^{123}I -iodomethyltyrosine (^{123}I -IMT). ^{18}F -FDOPA and ^{18}F -fluciclovine are FDA-approved, while ^{18}F -FET is undergoing evaluation for approval by the FDA.

Each of these radiolabeled AAs has found specific indications in various oncological settings. ^{11}C -MET, ^{18}F -FET and ^{18}F -FDOPA have been extensively used for the evaluation of brain tumors.^{15,103,104} Although ^{11}C -MET was frequently used in early PET studies exploiting the upregulated AA metabolism, it was later largely replaced by ^{18}F -labeled AA tracers, such as ^{18}F -FET and ^{18}F -FDOPA.¹⁰⁵ In general, all radiolabeled AAs show relatively low uptake by normal brain tissue,

and brain tumors can be distinguished from the surrounding normal brain tissue by increased AA uptake with high contrast. This altered metabolic activity underpins the rationale for several diagnostic aims: (1) to guide needle biopsy at diagnosis, (2) to differentiate neoplastic from nonneoplastic lesions, (3) to delineate tumor extent, (4) to distinguish tumor relapse from treatment-related changes, and (5) to assess treatment response.¹⁵ For example, in the ARTE trial (ClinicalTrials.gov identifier NCT01443676), patients aged 65 years or older with glioblastoma who received bevacizumab with or without radiotherapy performed poorly, with inferior OS when pretherapy and/or post-therapy ¹⁸F-FET uptake was elevated.¹⁰⁶ Moreover, several studies have demonstrated disagreement between pretherapy MRI and AA PET tumor volumes, which, if not taken into consideration, could lead to undertreatment using either modality alone.^{107–109} Consequently, radiolabeled AAs have become the preferred PET tracers in patients with brain tumors, and the use of AA PET as a supplement to MRI is recommended.^{15,110–112}

¹⁸F-FDOPA PET/CT is also useful in the detection and localization of pheochromocytoma and paraganglioma, with diagnostic performance varying considerably between the two entities and according to the different genetic mutation associated.^{113,114} In two meta-analyses, the pooled sensitivity at initial diagnosis was 79% for paraganglioma and 97% for pheochromocytoma.^{115,116} ¹⁸F-FDOPA PET is further recommended by the European Society of Medical Oncology in the preoperative evaluation of medullary thyroid carcinoma with a calcitonin level >500 pg/mL or when metastasis is suspected.¹⁶

With regard to ¹⁸F-fluciclovine, its recommended clinical use is in the evaluation of biochemical recurrence in prostate cancer as a second-choice imaging modality when PSMA PET is unavailable.⁷ Its use for radiotherapy planning in the setting of postsurgical biochemical recurrence has been found useful, as seen in the EMPIRE-1 trial (ClinicalTrials.gov identifier NCT01666808) in which there was an improvement in 3-year biochemical failure-free survival when used with conventional imaging versus conventional imaging alone to guide radiotherapy (75.5% vs. 63.0%, respectively; $p = .0028$).¹¹⁷

Emerging biologic targets for molecular imaging

There are multiple biologic targets that have been more recently investigated, showing considerable promise in cancer molecular imaging. Table 2 shows some of the emerging biologic targets and their respective radiotracers along with suggested clinical applications.^{118–124}

Among the most promising is the radiolabeled fibroblast-activating protein inhibitor (FAPI) imaging targeting fibroblasts recruited into the TME, thereby enabling cancer imaging. FAPI PET is proving to be a valuable alternative to FDG PET in the evaluation of various cancers in which FDG performance is suboptimal because of low FDG avidity or relatively high background uptake. Examples include sarcomas, gastrointestinal carcinomas, pancreatic adenocarcinomas, hepatocellular carcinomas, cholangiocarcinomas, and lung adenocarcinomas as well as breast, bladder, ovarian, and head and

neck cancers.¹¹⁸ Several, mostly retrospective studies comparing the performance of FAPI PET/CT versus FDG PET/CT in the same cancers are currently available. In ovarian cancer, Liu et al. observed that ⁶⁸Ga-FAPI PET/CT detected more metastatic peritoneal lesions in both lesion-based and patient-based analyses compared with FDG PET/CT at initial diagnosis and for recurrence, leading to a change in management for about 14% of patients.¹²⁵ More impressive changes in management (47.8%) were reported by Zhang et al. in HCC when staging FAPI and staging FDG were prospectively compared, with the former showing significantly superior intrahepatic and lymph node lesion detection.¹²⁶ Figure 5 illustrates the difference between FAPI PET and FDG PET performed in the same patient with HCC. In a retrospective study by Metzger et al., restaging FAPI PET for locally advanced or recurrent pancreatic adenocarcinoma resulted in a major change in planned radiotherapy in 52% of patients compared with contrast-enhanced CT alone.¹²⁷ Thus FAPI PET as a TME-centric probe may be used for staging, restaging, and response assessment instead of or in addition to the mainly cancer cell-centric FDG PET. Larger randomized clinical trials are needed to clearly establish a role for FAPI PET in the various settings and to determine whether its use improves patient outcome.

Another probe is the C-X-C chemokine receptor type 4 (CXCR4) ligand labeled with ⁶⁸Ga (e.g., ⁶⁸Ga-pentixafor and ⁶⁸Ga-pentixather), ⁶⁴Cu, and ¹⁸F, which is potentially useful in patients with non-Hodgkin lymphoma, lung cancer, breast cancer, HCC, and other solid tumors.¹¹⁹ The body of evidence supporting the clinical use of CXCR4 is less impressive compared with FAPI. However, ⁶⁸Ga-pentixafor has been compared with FDG in several studies, including a prospective one by Mayerhoefer et al. indicating superior performance of the former tracer in the pretherapy evaluation of mantle cell lymphoma.¹²⁸ Conversely, when applied for nasopharyngeal carcinoma staging and recurrence detection, no significant difference was reported between the two radiotracers.¹²⁹ Larger studies are needed to fully elucidate the potential of CXCR4 PET in various clinical scenarios.

Other agents include the glucagon-like peptide-1 receptor agonist exendin-4,¹²⁰ gastrin-releasing peptide receptor ligands (e.g., bombesin),¹²¹ carbohydrate antigen 19-9 antibody 5B1,¹²⁸ carbohydrate antigen IX antibody girentuximab,¹²² poly(adenosine diphosphate-ribose) polymerase inhibitors,¹²³ and tumor hypoxia-targeting agents (e.g., nitroimidazoles).¹²⁴ The tumor hypoxia tracers, such as ¹⁸F-fluoromisonidazole (FMISO), show promise in guiding radiotherapy planning to maximize efficacy and minimize risk as well as predicting response by determining baseline tumor hypoxia for head and neck and nonsmall cell lung cancer.^{130,131} One phase 2 clinical trial investigating radiotherapy dose escalation in head and neck cancer using ¹⁸F-FMISO PET demonstrated a significantly better response among nonhypoxic tumors (no ¹⁸F-FMISO uptake) and a 25% improvement in 5-year local disease control among patients with hypoxic tumors receiving dose-escalated radiotherapy compared with standard radiotherapy.¹³⁰ Other promising agents are monoclonal antibodies targeting receptor tyrosine kinases, including human epidermal growth factor receptor 2-targeting zirconium-89-trastuzumab for the assessment of human epidermal growth factor

TABLE 2 Biologic targets and associated radiotracers with promising applications in cancer molecular imaging.

Biologic target	Radiotracer(s)	Prospective cancer imaging applications
Fibroblast-activating protein (FAP) expressed in the tumor microenvironment	⁶⁸ Ga-labeled, ¹⁸ F-labeled, and ^{99m} Tc-labeled FAP inhibitors, such as FAPI-04 and FAPI-46	Sarcomas, gastrointestinal carcinomas, liver and biliary tract cancers, lung and pancreatic adenocarcinomas, and breast, bladder, ovarian, and head and neck cancers (Yang 2024 ¹¹⁸)
C-X-C motif chemokine receptor type 4 (CXCR4)	⁶⁸ Ga-labeled, ⁶⁴ Cu-labeled, ¹⁸ F-labeled, and ^{99m} Tc-labeled CXCR4 ligands, such as pentixafor and pentixafor	Non-Hodgkin lymphoma, lung cancer, breast cancer, hepatocellular carcinoma, and other solid tumors (Cheng 2024 ¹¹⁹)
Glucagon-like peptide-1 receptor (GLP-1R)	⁶⁸ Ga-labeled, ¹⁸ F-labeled, ^{99m} Tc-labeled, and ¹¹¹ In-labeled GLP-1R agonist (exendin-4)	Insulinomas (Boss 2024 ¹²⁰)
Gastrin-releasing peptide receptor (GRPR)	⁶⁸ Ga-labeled, ⁶⁴ Cu-labeled, ¹⁸ F-labeled, ¹¹¹ In-labeled, and ^{99m} Tc-labeled GRPR ligands (e.g., bombesin)	Prostate and breast cancer (Chernov 2023 ¹²¹)
Receptor tyrosine kinases (RTKs), immune checkpoints and immune cell receptors	⁶⁴ Cu-labeled and ⁸⁹ Zr-labeled receptor tyrosine kinase antibodies (e.g., trastuzumab, bevacizumab, pembrolizumab)	Breast, gastric, ovarian, nonsmall cell lung, colorectal, and esophageal cancer as well as melanoma and squamous cell carcinoma of the head and neck (Manafi-Farid 2022 ¹²²)
	⁸⁹ Zr-labeled antibodies against CD4 and CD8 expressed on tumor-infiltrating lymphocytes (e.g., IAB22M2C)	Lung cancer (Manafi-Farid 2022 ¹²²)
	⁶⁴ Cu-labeled polyglucose nanoparticles for tumor-associated macrophages (e.g., macrin)	Lung cancer (Manafi-Farid 2022 ¹²²)
	⁸⁹ Zr-labeled antibodies targeting cancer stem cell biomarkers (e.g., bstrongomab, anti-CD133, anti-LGR5)	Prostate cancer, colorectal cancer, and central nervous system tumors (Manafi-Farid 2022 ¹²²)
Carbohydrate antigen 19-9 (CA 19-9)	⁸⁹ Zr-5B1	Pancreatic ductal adenocarcinoma (Manafi-Farid 2022 ¹²²)
Carbohydrate antigen IX	¹²⁴ I-girentuximab and ⁸⁹ Zr-girentuximab	Renal cell carcinoma (Manafi-Farid 2022 ¹²²)
Poly(adenosine diphosphate-ribose) polymerase (PARP)	¹⁸ F-labeled and ¹²³ I-labeled PARP inhibitors (e.g., olaparib)	Prostate and breast cancer (Xu 2022 ¹²³)
Tumor hypoxia	¹⁸ F-labeled nitroimidazoles, including FMISO, FAZA, FETNIM, and EF5, as well as ⁶⁴ Cu-ATSM	Glioma, breast, head and neck, cervical, esophageal, and lung cancer and rhabdomyosarcoma (Perez 2023 ¹²⁴)

Abbreviations: ¹⁸F, fluorine-18; ⁶⁴Cu, copper-64; ⁶⁸Ga, gallium-68; ⁸⁹Zr, zirconium-89; ⁹⁹Tc, technetium-99 isomer; ¹¹¹In, indium-111; ¹²³I, iodine-123; ¹²⁴I, iodine-124; ¹⁷⁷Lu, lutetium-177; ATSM, diacetyl-bis(N4-methylthiosemicarbazone); DOTA, dodecane tetraacetic acid; DOTATATE, DOTA-octreotate; DOTATOC, DOTA-octreotide; FAZA, fluoroazomycin arabinoside; FETNIM, fluoroerythronitroimidazole; FMISO, fluoromisonidazole; LGR5, leucine-rich repeat-containing G-protein-coupled receptor 5 precursor.

receptor 2-positive malignancies and predicting response to targeted therapy,¹³² as well as antibodies targeting immune checkpoints, immune cells in the TME, such as CD4-positive or CD8-positive tumor-infiltrating lymphocytes, and tumor-associated macrophages as well as cancer stem cell biomarkers. These tracers are particularly useful for characterizing the TME and predicting response to immunotherapy for which there are ongoing clinical trials (e.g., ClinicalTrials.gov identifier NCT04168528).^{122,133}

CONCLUSION AND PROSPECTS

By radiolabeling appropriate probes capable of targeting various aspects of cancer biology, molecular imaging provides a noninvasive method of cancer evaluation relevant for patient-specific

(individualized) precision medicine. Molecular imaging with nuclear probes alongside advanced PET technology is spearheading the growing significance of this imaging approach in the personalization of cancer care. Multiple nuclear probes beyond FDG, primarily PET tracers discussed in this review, are currently used against specific biologic targets addressing specific clinical scenarios and guiding therapy. Some of these probes are already approved by the FDA and the European Medicines Agency and are now recognized as part of the standard of care, such as PSMA for prostate cancer, somatostatin analogs for NETs, and ¹⁸F-FES for breast cancer (particularly invasive lobular breast cancer). Others, especially those targeting the TME, such as FAPI and CXCR4 ligands, are being investigated and validated by prospective clinical trials to evaluate their potential and impact on patient management.

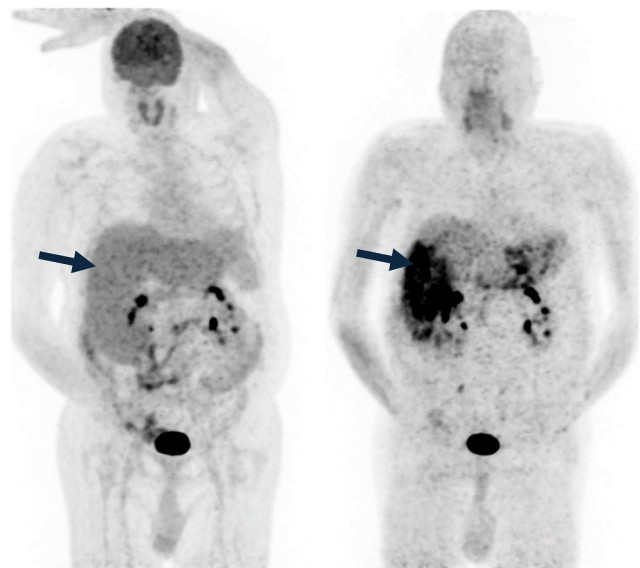

FIGURE 5 A case of biopsy-proven hepatocellular carcinoma in which (Left) FDG PET was first performed for evaluation before biopsy followed by (Right) FAPI PET when results on FDG, MRI, and CT were inconclusive. FAPI was positive for multifocal liver involvement (arrow), whereas FDG was not suggestive. CT indicates computed tomography; FAPI, fibroblast-activating protein inhibitor; FDG, fluorodeoxyglucose; MRI, magnetic resonance imaging; PET, positron emission tomography.

Additional ligands with different targets are expected to be discovered and evaluated. The combination of molecular imaging with advanced translational techniques, such as single-cell sequencing, spatial transcriptomics, or proteomics that can uncover surface-associated and tumor-specific molecular targets, enables the development of highly specific imaging probes that might even be adapted to the evolving tumor biology. A recent study by Wang and colleagues demonstrates the potential of such a data-driven approach to identify molecular targets.¹³⁴ Spatial transcriptomics and proteomics of human surgical samples from patients with pancreatic ductal adenocarcinoma were used to select appropriate targets, which led to the development of a peptide-based molecular imaging agent for PET imaging of tight junction protein expression. These developments, in combination with bimodal molecular imaging probes that are currently under investigation and combine radiolabels with fluorescence, are highly promising.¹³⁵ To this end, bimodal molecular agents could be used for concomitant PET imaging, optical surgical navigation, and targeted radiopharmaceutical therapy, guiding precision oncology strategies and opening new avenues for diagnostic and theranostic applications.

Finally, by interrogating various mechanisms involved at the level of both the cancer cell and the TME, cancer molecular imaging can also provide insights to improve current understanding of tumor growth and response to treatment.

ACKNOWLEDGMENTS

The authors thank Dr Richard P. Baum from CURANOSTICUM Wiesbaden-Frankfurt at DKD Helios Klinik for supplying the images in

Figure 1, Dr Sarah Murad from the Kuwait Cancer Control Center for supplying the images in Figure 2, and Dr Mohammad Haider from the American University of Beirut for the supplying the images in Figure 5. The research presented in this review received no dedicated external funding. Felix M. Mottaghy is supported by the German Research Foundation within the framework of Research Training Group 2375 (Tumor-Targeted Drug Delivery; Grant 331065168) and Clinical Research Unit 5011 ("Integrating Emerging Methods to Advance Translational Kidney Research [InteraKD]"; Project 445703531).

CONFLICT OF INTEREST STATEMENT

Phillip Lohmann reports support for professional activities from Blue Earth Diagnostics and Servier Pharmaceuticals LLC outside the submitted work. Felix M. Mottaghy reports institutional grants/contracts from GE Precision Healthcare LLC, NanoMab Technology Ltd., Radiopharm Ltd., and Siemens Healthcare; and personal/consulting fees from Advanced Accelerator Applications (AAA) GmbH/Novartis, CURIUMTM, NanoMab Technology Ltd., and Telix Pharmaceuticals outside the submitted work. The remaining authors disclosed no conflicts of interest.

ORCID

Malik E. Juweid   <https://orcid.org/0000-0002-6294-8118>

Soud F. Al-Qasem   <https://orcid.org/0000-0002-6921-7748>

Fadlo R. Khuri   <https://orcid.org/0000-0002-8638-7618>

Andrea Gallamini   <https://orcid.org/0000-0002-2054-7412>

Philipp Lohmann   <https://orcid.org/0000-0002-5360-046X>

Felix M. Mottaghy   <https://orcid.org/0000-0002-7212-6521>

REFERENCES

1. Yue P, Nagendraraj T, Wang G, Jin Z, Angelovski G. The role of responsive MRI probes in the past and the future of molecular imaging. *Chem Sci*. 2024;15(48):20122-20154. doi:10.1039/d4sc04849k
2. Derks YHW, Rijpkema M, Amatdjais-Groenen HIV, et al. Strain-promoted azide-alkyne cycloaddition-based PSMA-targeting ligands for multimodal intraoperative tumor detection of prostate cancer. *Bioconjug Chem*. 2022;33(1):194-205. doi:10.1021/acs.bioconjugchem.1c00537
3. Juweid ME, Cheson BD. Positron-emission tomography and assessment of cancer therapy. *N Engl J Med*. 2006;354(5):496-507. doi:10.1056/nejmra050276
4. Fletcher JW, Djulbegovic B, Soares HP, et al. Recommendations on the use of 18F-FDG PET in oncology. *J Nucl Med*. 2008;49(3):480-508. doi:10.2967/jnumed.107.047787
5. Shah MH, Goldner WS, Benson AB, et al. Neuroendocrine and Adrenal Tumors, version 2.2021, NCCN Clinical Practice Guidelines in Oncology. *J Natl Compr Canc Netw*. 2021;19(7):839-868. doi:10.6004/jncn.2021.0032
6. Albert NL, Preusser M, Traub-Weidinger T, et al. Joint EANM/EANO/RANO/SNMMI practice guideline/procedure standards for diagnostics and therapy (theranostics) of meningiomas using radiolabeled somatostatin receptor ligands: version 1.0. *Eur J Nucl Med Mol Imaging*. 2024;51(12):3662-3679. doi:10.1007/s00259-024-06783-x
7. Schaeffer EM, Srinivas S, Adra N, et al. NCCN Guidelines® Insights: Prostate Cancer, version 3.2024. *J Natl Compr Canc Netw*. 2024;22(3):140-150. doi:10.6004/jncn.2024.0019

8. Taieb D, Hicks RJ, Hindié E, et al. European Association of Nuclear Medicine practice guideline/Society of Nuclear Medicine and Molecular Imaging procedure standard 2019 for radionuclide imaging of pheochromocytoma and paraganglioma. *Eur J Nucl Med Mol Imaging*. 2019;46(10):2112-2137. doi:10.1007/s00259-019-04398-1
9. Brisse HJ, McCarville MB, Granata C, et al. Guidelines for imaging and staging of neuroblastic tumors: consensus report from the International Neuroblastoma Risk Group Project. *Radiology*. 2011;261(1):243-257. doi:10.1148/radiol.11101352
10. Ulaner GA, Mankoff DA, Clark AS, et al. Summary: appropriate use criteria for estrogen receptor-targeted PET imaging with 16 α -18F-fluoro-17 β -fluoroestradiol. *J Nucl Med*. 2023;64(3):351-354. doi:10.2967/jnumed.123.265420
11. Minamimoto R, Fayad L, Vose J, et al. 18F-fluorothymidine PET is an early and superior predictor of progression-free survival following chemoimmunotherapy of diffuse large B cell lymphoma: a multicenter study. *Eur J Nucl Med Mol Imaging*. 2021;48(9):2883-2893. doi:10.1007/s00259-021-05353-9
12. Christensen TN, Langer SW, Persson G, et al. 18F-FLT PET/CT adds value to 18F-FDG PET/CT for diagnosing relapse after definitive radiotherapy in patients with lung cancer: results of a prospective clinical trial. *J Nucl Med*. 2021;62(5):628-635. doi:10.2967/jnumed.120.247742
13. Kostakoglu L, Duan F, Idowu MO, et al. A phase II study of 3'-deoxy-3'-18F-fluorothymidine PET in the assessment of early response of breast cancer to neoadjuvant chemotherapy: results from ACRIN 6688. *J Nucl Med*. 2015;56(11):1681-1689. doi:10.2967/jnumed.115.160663
14. Bashir A, Vestergaard MB, Marner L, et al. PET imaging of meningioma with 18F-FLT: a predictor of tumour progression. *Brain*. 2020;143(11):3308-3317. doi:10.1093/brain/awaa267
15. Law I, Albert NL, Arbizu J, et al. Joint EANM/EANO/RANO practice guidelines/SNMMI procedure standards for imaging of gliomas using PET with radiolabelled amino acids and [18F]FDG: version 1.0. *Eur J Nucl Med Mol Imaging*. 2019;46(3):540-557. doi:10.1007/s00259-018-4207-9
16. Filetti S, Durante C, Hartl D, et al.; ESMO Guidelines Committee. Thyroid cancer: ESMO Clinical Practice Guidelines for diagnosis, treatment and follow-up. *Ann Oncol*. 2019;30(12):1856-1883. doi:10.1093/annonc/mdz400
17. Reubi J, Waser B, Schaer JC, Laissue JA. Somatostatin receptor sst1-sst5 expression in normal and neoplastic human tissues using receptor autoradiography with subtype-selective ligands. *Eur J Nucl Med*. 2001;28(7):836-846. doi:10.1007/s002590100541
18. Lin Z, Zhu W, Zhang J, Miao W, Yao S, Huo L. Head-to-head comparison of 68Ga-NODAGA-JR11 and 68Ga-DOTATATE PET/CT in patients with metastatic, well-differentiated neuroendocrine tumors: interim analysis of a prospective bicenter study. *J Nucl Med*. 2023;64(9):1406-1411. doi:10.2967/jnumed.122.264890
19. Viswanathan R, Ballal S, Yadav MP, et al. Head-to-head comparison of SSTR antagonist [68Ga]Ga-DATA^{3m}-LM4 with SSTR agonist [68Ga]Ga-DOTANOC PET/CT in patients with well-differentiated gastroenteropancreatic neuroendocrine tumors: a prospective imaging study. *Pharmaceuticals (Basel)*. 2024;17(3):275. doi:10.3390/ph17030275
20. Gabriel M, Decristoforo C, Kendler D, et al. 68Ga-DOTA-Tyr3-octreotide PET in neuroendocrine tumors: comparison with somatostatin receptor scintigraphy and CT. *J Nucl Med*. 2007;48(4):508-518. doi:10.2967/jnumed.106.035667
21. Graham MM, Gu X, Ginader T, Breheny P, Sunderland JJ. 68Ga-DOTATOC imaging of neuroendocrine tumors: a systematic review and metaanalysis. *J Nucl Med*. 2017;58(9):1452-1458. doi:10.2967/jnumed.117.191197
22. Strosberg J, El-Haddad G, Wolin E, et al. Phase 3 trial of 177Lu-dotatate for midgut neuroendocrine tumors. *N Engl J Med*. 2017;376(2):125-135. doi:10.1056/nejmoa1607427
23. Rachinger W, Stoecklein VM, Terpolilli NA, et al. Increased 68Ga-DOTATATE uptake in PET imaging discriminates meningioma and tumor-free tissue. *J Nucl Med*. 2015;56(3):347-353. doi:10.2967/jnumed.114.149120
24. Mahase SS, Roth O, Brien DA, et al. [68Ga]-DOTATATE PET/MRI as an adjunct imaging modality for radiation treatment planning of meningiomas. *Neurooncol Adv*. 2021;3(1):vdab012. doi:10.1093/noajnl/vdab012
25. Janssen I, Blanchet EM, Adams K, et al. Superiority of [68Ga]-DOTATATE PET/CT to other functional imaging modalities in the localization of SDHB-associated metastatic pheochromocytoma and paraganglioma. *Clin Cancer Res*. 2015;21(17):3888-3895. doi:10.1158/1078-0432.ccr-14-2751
26. Janssen I, Chen CC, Millo CM, et al. PET/CT comparing 68Ga-DOTATATE and other radiopharmaceuticals and in comparison with CT/MRI for the localization of sporadic metastatic pheochromocytoma and paraganglioma. *Eur J Nucl Med Mol Imaging*. 2016;43(10):1784-1791. doi:10.1007/s00259-016-3357-x
27. Haddad RI, Bischoff L, Ball D, et al. Thyroid Carcinoma, version 2.2022, NCCN Clinical Practice Guidelines in Oncology. *J Natl Compr Canc Netw*. 2022;20(8):925-951. doi:10.6004/jnccn.2022.0040
28. Bilen MA, Akintayo A, Liu Y, et al. Prognostic evaluation of metastatic castration resistant prostate cancer and neuroendocrine prostate cancer with [68Ga]Ga DOTATATE PET-CT. *Cancers (Basel)*. 2022;14(24):6039. doi:10.3390/cancers14246039
29. Nesari Javan F, Aryana K, Askari E. Prostate cancer with neuroendocrine differentiation recurring after treatment with 177Lu-PSMA. *Clin Nucl Med*. 2021;46(9):e480-e482. doi:10.1097/rlu.0000000000003685
30. Kroiss A, Putzer D, Uprimny C, et al. Functional imaging in pheochromocytoma and neuroblastoma with 68Ga-DOTA-Tyr3-octreotide positron emission tomography and 123I-metaiodobenzylguanidine. *Eur J Nucl Med Mol Imaging*. 2011;38(5):865-873. doi:10.1007/s00259-010-1720-x
31. Shahrokhi P, Emami-Ardekani A, Harsini S, et al. 68Ga-DOTATATE PET/CT compared with 131I-MIBG SPECT/CT in the evaluation of neural crest tumors. *Asia Ocean J Nucl Med Biol*. 2020;8(1):8-17. doi:10.22038/aojnmb.2019.41343.1280
32. Kong G, Hofman MS, Murray WK, et al. Initial experience with gallium-68 DOTA-octreotate PET/CT and peptide receptor radionuclide therapy for pediatric patients with refractory metastatic neuroblastoma. *J Pediatr Hematol Oncol*. 2016;38(2):87-96. doi:10.1097/mpb.0000000000000411
33. Novruzov F, Aliyev A, Wan MYS, et al. The value of [68Ga]Ga-DOTA-TATE PET/CT in diagnosis and management of suspected pituitary tumors. *Eur J Hybrid Imaging*. 2021;5(1):10. doi:10.1186/s41824-021-00104-3
34. Morris MJ, Rowe SP, Gorin MA, et al. Diagnostic performance of 18F-DCFPyL-PET/CT in men with biochemically recurrent prostate cancer: results from the CONDOR phase III, multicenter study. *Clin Cancer Res*. 2021;27(13):3674-3682. doi:10.1158/1078-0432.ccr-20-4573
35. Verma P, Singh BK, Sudhan MD, et al. 68Ga-PSMA-11 PET/CT imaging in brain gliomas and its correlation with clinicopathological prognostic parameters. *Clin Nucl Med*. 2023;48(12):e559-e563. doi:10.1097/rlu.0000000000004903
36. Cornford P, van den Bergh RCN, Briers E, et al. EAU-EANM-ESTRO-ESUR-ISUP-SIOG guidelines on prostate cancer—2024 update. Part I: screening, diagnosis, and local treatment with curative intent. *Eur Urol*. 2024;86(2):148-163. doi:10.1016/j.eururo.2024.03.027

37. Tilki D, van den Bergh RCN, Briers E, et al. EAU-EANM-ESTRO-ESUR-ISUP-SIOG guidelines on prostate cancer. Part II—2024 update: treatment of relapsing and metastatic prostate cancer. *Eur Urol*. 2024;86(2):164-182. doi:10.1016/j.eururo.2024.04.010
38. Stranne J, Henry A, Oprea-Lager DE;EAU-EANM-ESTRO-ESUR-ISUP-SIOG Prostate Cancer Guidelines Panel. Use of prostate-specific membrane antigen positron emission tomography/computed tomography for nodal staging in prostate cancer and tailoring of treatment: a continuing conundrum. *Eur Urol*. 2025;87(2):108-109. doi:10.1016/j.eururo.2024.11.025
39. Hofman MS, Lawrentschuk N, Francis RJ, et al. Prostate-specific membrane antigen PET-CT in patients with high-risk prostate cancer before curative-intent surgery or radiotherapy (proPSMA): a prospective, randomised, multicentre study. *Lancet*. 2020;395(10231):1208-1216. doi:10.1016/s0140-6736(20)30314-7
40. Kroenke M, Mirzoyan L, Horn T, et al. Matched-pair comparison of 68Ga-PSMA-11 and 18F-rhPSMA-7 PET/CT in patients with primary and biochemical recurrence of prostate cancer: frequency of non-tumor-related uptake and tumor positivity. *J Nucl Med*. 2021;62(8):1082-1088. doi:10.2967/jnumed.120.251447
41. Jiang Z, Guo J, Hu L, Yang S, Meng B, Tang Q. Diagnostic performance of 18F-DCFPyL PET vs. 68Ga-PSMA PET/CT in patients with suspected prostate cancer: a systemic review and meta-analysis. *Oncol Lett*. 2024;27(4):188. doi:10.3892/ol.2024.14321
42. Dietlein M, Kobe C, Kuhnert G, et al. Comparison of [18F]DCFPyL and [68Ga]Ga-PSMA-HBED-CC for PSMA-PET imaging in patients with relapsed prostate cancer. *Mol Imaging Biol*. 2015;17(4):575-584. doi:10.1007/s11307-015-0866-0
43. Ma J, Yang Q, Ye X, et al. Head-to-head comparison of prostate-specific membrane antigen PET and multiparametric MRI in the diagnosis of pretreatment patients with prostate cancer: a meta-analysis. *Eur Radiol*. 2023;34(6):4017-4037. doi:10.1007/s00330-023-10436-2
44. Anttinen M, Ettala O, Malaspina S, et al. A prospective comparison of 18F-prostate-specific membrane antigen-1007 positron emission tomography computed tomography, whole-body 1.5 T magnetic resonance imaging with diffusion-weighted imaging, and single-photon emission computed tomography/computed tomography with traditional imaging in primary distant metastasis staging of prostate cancer (PROSTAGE). *Eur Urol Oncol*. 2021;4(4):635-644. doi:10.1016/j.euo.2020.06.012
45. Leow BYJ, Eade T, Hruby G, et al. Prognostic impact of prostate-specific membrane antigen positron emission tomography (PSMA PET) staging for clinically node-positive prostate cancer. *J Med Imaging Radiat Oncol*. 2024;68(6):721-728. doi:10.1111/1754-9485.13655
46. Onal C, Guler OC, Erpolat P, et al. Evaluation of treatment outcomes of prostate cancer patients with lymph node metastasis treated with definitive radiotherapy. *Clin Nucl Med*. 2024;49(8):e383-e389. doi:10.1097/rlu.0000000000005284
47. Jeet V, Parkinson B, Song R, Sharma R, Hoyle M. Histopathologically validated diagnostic accuracy of PSMA-PET/CT in the primary and secondary staging of prostate cancer and the impact of PSMA-PET/CT on clinical management: a systematic review and meta-analysis. *Semin Nucl Med*. 2023;53(5):706-718. doi:10.1053/j.semnuclmed.2023.02.006
48. Wang B, Liu C, Wei Y, et al. A prospective trial of 68Ga-PSMA and 18F-FDG PET/CT in nonmetastatic prostate cancer patients with an early PSA progression during castration. *Clin Cancer Res*. 2020;26(17):4551-4558. doi:10.1158/1078-0432.ccr-20-0587
49. Emmett L, Metser U, Bauman G, et al. Prospective, multisite, international comparison of 18F-fluoromethylcholine PET/CT, multiparametric MRI, and 68Ga-HBED-CC PSMA-11 PET/CT in men with high-risk features and biochemical failure after radical prostatectomy: clinical performance and patient outcomes. *J Nucl Med*. 2019;60(6):794-800. doi:10.2967/jnumed.118.220103
50. Madan RA, Yu EY, Posadas EM, Lee RJ, Karzai F, Choyke PL. Restaging with prostate-specific membrane antigen imaging in metastatic castration-resistant prostate cancer: when seeing more is detrimental to care. *J Clin Oncol*. 2024;42(19):2242-2244. doi:10.1200/jco.23.02727
51. Sartor O, de Bono J, Chi KN, et al. Lutetium-177-PSMA-617 for metastatic castration-resistant prostate cancer. *N Engl J Med*. 2021;385(12):1091-1103. doi:10.1056/nejmoa2107322
52. Nikitas J, Lam E, Booker KA, et al. Randomized trial of prostate-specific membrane antigen PET/CT before definitive radiotherapy for unfavorable intermediate- and high-risk prostate cancer (PSMA-dRT Trial). *J Nucl Med*. 2024;65(7):1076-1079. doi:10.2967/jnumed.123.267004
53. Armstrong WR, Kishan AU, Booker KM, et al. Impact of prostate-specific membrane antigen positron emission tomography/computed tomography on prostate cancer salvage radiotherapy management: results from a prospective multicenter randomized phase 3 trial (PSMA-SRT NCT03582774). *Eur Urol*. 2024;86(1):52-60. doi:10.1016/j.eururo.2024.01.012
54. Zamboglou C, Staus P, Wolkewitz M, et al. Better oncological outcomes after prostate-specific membrane antigen positron emission tomography-guided salvage radiotherapy following prostatectomy. *Eur Urol Focus*. 2024. doi:10.1016/j.euf.2024.11.006
55. Seitz AK, Rauscher I, Haller B, et al. Preliminary results on response assessment using 68Ga-HBED-CC-PSMA PET/CT in patients with metastatic prostate cancer undergoing docetaxel chemotherapy. *Eur J Nucl Med Mol Imaging*. 2018;45(4):602-612. doi:10.1007/s00259-017-3887-x
56. Albalooshi B, Al Sharhan M, Bagheri F, et al. Direct comparison of 99mTc-PSMA SPECT/CT and 68Ga-PSMA PET/CT in patients with prostate cancer. *Asia Ocean J Nucl Med Biol*. 2020;8(1):1-7. doi:10.22038/aojnmb.219.43943.1293
57. Werner P, Neumann C, Eiber M, Wester HJ, Schottelius M. [99mTc]Tc-PSMA-I&S-SPECT/CT: experience in prostate cancer imaging in an outpatient center. *EJNMMI Res*. 2020;10(1):45. doi:10.1186/s13550-020-00635-z
58. Li B, Duan L, Shi J, et al. Diagnostic performance of 99mTc-HYNIC-PSMA SPECT/CT for biochemically recurrent prostate cancer after radical prostatectomy. *Front Oncol*. 2022;12:1072437. doi:10.3389/fonc.2022.1072437
59. Fallahi B, Khademi N, Karamzade-Ziarati N, et al. 99mTc-PSMA SPECT/CT versus 68Ga-PSMA PET/CT in the evaluation of metastatic prostate cancer. *Clin Nucl Med*. 2021;46(2):e68-e74. doi:10.1097/rlu.0000000000003410
60. Buteau JP, Martin AJ, Emmett L, et al. PSMA and FDG-PET as predictive and prognostic biomarkers in patients given [177Lu]Lu-PSMA-617 versus cabazitaxel for metastatic castration-resistant prostate cancer (TheraP): a biomarker analysis from a randomised, open-label, phase 2 trial. *Lancet Oncol*. 2022;23(11):1389-1397. doi:10.1016/s1470-2045(22)00605-2
61. Liu D, Cheng G, Ma X, et al. PET/CT using 68Ga-PSMA-617 versus 18F-fluorodeoxyglucose to differentiate low- and high-grade gliomas. *J Neuroimaging*. 2021;31(4):733-742. doi:10.1111/jon.12856
62. van Boxtel W, Lütje S, van Engen-van Grunsven ICH, et al. 68Ga-PSMA-HBED-CC PET/CT imaging for adenoid cystic carcinoma and salivary duct carcinoma: a phase 2 imaging study. *Theranostics*. 2020;10(5):2273-2283. doi:10.7150/thno.38501
63. Udovicich C, Callahan J, Bressel M, et al. Impact of prostate-specific membrane antigen positron emission tomography/computed tomography in the management of oligometastatic renal cell carcinoma. *Eur Urol Open Sci*. 2022;44:60-68. doi:10.1016/j.euro.2022.08.001

64. Verburg FA, Krohn T, Heinzel A, Mottaghy FM, Behrendt FF. First evidence of PSMA expression in differentiated thyroid cancer using [68Ga]PSMA-HBED-CC PET/CT. *Eur J Nucl Med Mol Imaging*. 2015;42(10):1622-1623. doi:10.1007/s00259-015-3065-y
65. Oderinde OM, Narayanan M, Olcott P, et al. Demonstration of real-time positron emission tomography biology-guided radiotherapy delivery to targets. *Med Phys*. 2024;51(8):5672-5681. doi:10.1002/mp.16999
66. Vitzthum LK, Surucu M, Gensheimer MF, et al. BIOGUIDE-X: a first-in-human study of the performance of positron emission tomography-guided radiation therapy. *Int J Radiat Oncol Biol Phys*. 2024;118(5):1172-1180. doi:10.1016/j.ijrobp.2023.12.019
67. Gaudreault M, Chang D, Hardcastle N, et al. Feasibility of biology-guided radiotherapy using PSMA-PET to boost to dominant intraprostatic tumour. *Clin Transl Radiat Oncol*. 2022;35:84-89. doi:10.1016/j.ctro.2022.05.005
68. Gaudreault M, Chang D, Hardcastle N, et al. Feasibility of biology-guided radiotherapy for metastatic renal cell carcinoma driven by PSMA PET imaging. *Clin Transl Radiat Oncol*. 2023;40:100608. doi:10.1016/j.ctro.2023.100608
69. Aboian MS, Huang S, Hernandez-Pampaloni M, et al. 124I-MIBG PET/CT to monitor metastatic disease in children with relapsed neuroblastoma. *J Nucl Med*. 2021;62(1):43-47. doi:10.2967/jnumed.120.243139
70. Wang P, Li T, Liu Z, et al. [18F]MFBG PET/CT outperforming [123I] MIBG SPECT/CT in the evaluation of neuroblastoma. *Eur J Nucl Med Mol Imaging*. 2023;50(10):3097-3106. doi:10.1007/s00259-023-06221-4
71. Timmers HJLM, Eisenhofer G, Carrasquillo JA, et al. Use of 6-[18F]-fluorodopamine positron emission tomography (PET) as first-line investigation for the diagnosis and localization of non-metastatic and metastatic pheochromocytoma (PHEO). *Clin Endocrinol*. 2009;71(1):11-17. doi:10.1111/j.1365-2265.2008.03496.x
72. Evangelista L, Guarneri V, Franco Conte P. 18F-fluoroestradiol positron emission tomography in breast cancer patients: systematic review of the literature & meta-analysis. *Curr Radiopharm*. 2016;9(3):244-257. doi:10.2174/1874471009666161019144950
73. Kiatkittikul P, Mayurasakorn S, Promteangtrong C, et al. Head-to-head comparison of 18F-FDG and 18F-FES PET/CT for initial staging of ER-positive breast cancer patients. *Eur J Hybrid Imaging*. 2023;7(1):23. doi:10.1186/s41824-023-00176-3
74. Covington MF, Hoffman JM, Morton KA, et al. Prospective pilot study of 18F-fluoroestradiol PET/CT in patients with invasive lobular carcinomas. *AJR Am J Roentgenol*. 2023;221(2):228-239. doi:10.2214/ajr.22.28809
75. Ulaner GA, Jhaveri K, Chandarlapaty S, et al. Head-to-head evaluation of 18F-FES and 18F-FDG PET/CT in metastatic invasive lobular breast cancer. *J Nucl Med*. 2021;62(3):326-331. doi:10.2967/jnumed.120.247882
76. Liu C, Ma G, Xu X, Song S, Yang Z. Can 18F-FES PET improve the evaluation of 18F-FDG PET in patients with metastatic invasive lobular carcinoma? *Clin Nucl Med*. 2024;49(4):301-307. doi:10.1097/rlu.0000000000005085
77. Boers J, Loudini N, de Haas RJ, et al. Analyzing the estrogen receptor status of liver metastases with [18F]-FES-PET in patients with breast cancer. *Diagnostics (Basel)*. 2021;11(11):2019. doi:10.3390/diagnostics11112019
78. Ivanidze J, Sharbatdaran A, McCalla A, et al. [18F]-fluoroestradiol (FES) brain PET in the evaluation of patients with estrogen receptor positive breast cancer and known or suspected brain metastases. *Eur J Radiol*. 2024;181:111791. doi:10.1016/j.ejrad.2024.111791
79. Yamada S, Tsuyoshi H, Yamamoto M, et al. Prognostic value of 16 α -18F-fluoro-17 β -estradiol PET as a predictor of disease outcome in endometrial cancer: a prospective study. *J Nucl Med*. 2021;62(5):636-642. doi:10.2967/jnumed.120.244319
80. Roze JF, van Meurs HS, Monroe GR, et al. [18F]FDG and [18F]FES positron emission tomography for disease monitoring and assessment of anti-hormonal treatment eligibility in granulosa cell tumors of the ovary. *Oncotarget*. 2021;12(7):665-673. doi:10.18632/oncotarget.27925
81. van Kruchten M, de Vries EFJ, Arts HJG, et al. Assessment of estrogen receptor expression in epithelial ovarian cancer patients using 16 α -18F-fluoro-17 β -estradiol PET/CT. *J Nucl Med*. 2015;56(1):50-55. doi:10.2967/jnumed.114.147579
82. Tsujikawa T, Yoshida Y, Mori T, et al. Uterine tumors: pathophysiologic imaging with 16 α -[18F]fluoro-17 β -estradiol and 18F fluorodeoxyglucose PET—initial experience. *Radiology*. 2008;248(2):599-605. doi:10.1148/radiol.2482071379
83. Hoshikawa H, Mori T, Yamamoto Y, et al. Prognostic value comparison between 18F-FLT PET/CT and 18F-FDG PET/CT volume-based metabolic parameters in patients with head and neck cancer. *Clin Nucl Med*. 2015;40(6):464-468. doi:10.1097/rlu.0000000000000652
84. May IJ, Nowak AK, Francis RJ, Ebert MA, Dhaliwal SS. The prognostic value of F18 fluorothymidine positron emission tomography for assessing the response of malignant pleural mesothelioma to chemotherapy—a prospective cohort study. *J Med Imaging Radiat Oncol*. 2024;68(1):57-66. doi:10.1111/1754-9485.13592
85. Fukuda Y, Yamamoto Y, Mitamura K, et al. 4'-[methyl-11C]-thiothymidine as a proliferation imaging tracer for detection of colorectal cancer: comparison with 18F-FDG. *Ann Nucl Med*. 2019;33(11):822-827. doi:10.1007/s12149-019-01393-2
86. McHugh CI, Lawhorn-Crews JM, Modi D, et al. Effects of capecitabine treatment on the uptake of thymidine analogs using exploratory PET imaging agents: 18F-FAU, 18F-FMAU, and 18F-FLT. *Cancer Imaging*. 2016;16(1):34. doi:10.1186/s40644-016-0092-2
87. McGuire SM, Bhatia SK, Sun W, et al. Using [18F]fluorothymidine imaged with positron emission tomography to quantify and reduce hematologic toxicity due to chemoradiation therapy for pelvic cancer patients. *Int J Radiat Oncol Biol Phys*. 2016;96(1):228-239. doi:10.1016/j.ijrobp.2016.04.009
88. McGuire SM, Menda Y, Boles Ponto LL, Gross B, Juweid M, Bayouth JE. A methodology for incorporating functional bone marrow sparing in IMRT planning for pelvic radiation therapy. *Radiother Oncol*. 2011;99(1):49-54. doi:10.1016/j.radonc.2011.01.025
89. Rybka J, Małkowski B, Olejniczak M, et al. Comparing radioactive tracers 18F-FDG and 18F-FLT in the staging of diffuse large B-cell lymphoma by PET/CT examination: a single-center prospective study. *Adv Clin Exp Med*. 2019;28(8):1095-1099. doi:10.17219/acem/104558
90. Mori M, Fujioka T, Ichikawa R, et al. Comparison of 18F-fluorothymidine positron emission tomography/computed tomography and 18F-fluorodeoxyglucose positron emission tomography/computed tomography in patients with breast cancer. *Tomography*. 2022;8(5):2533-2546. doi:10.3390/tomography8050211
91. Wang FL, Tan YY, Gu XM, et al. Comparison of positron emission tomography using 2-[18F]-fluoro-2-deoxy-D-glucose and 3-deoxy-3-[18F]-fluorothymidine in lung cancer imaging. *Chin Med J (Engl)*. 2016;129(24):2926-2935. doi:10.4103/0366-6999.195468
92. Elmi A, Makvandi M, Weng CC, et al. Cell-proliferation imaging for monitoring response to CDK4/6 inhibition combined with endocrine-therapy in breast cancer: comparison of [18F]FLT and [18F]ISO-1 PET/CT. *Clin Cancer Res*. 2019;25(10):3063-3073. doi:10.1158/1078-0432.ccr-18-2769
93. Ma G, Liu C, Lian W, et al. 18F-FLT PET/CT imaging for early monitoring response to CDK4/6 inhibitor therapy in triple negative

- breast cancer. *Ann Nucl Med*. 2021;35(5):600-607. doi:[10.1007/s12149-021-01603-w](https://doi.org/10.1007/s12149-021-01603-w)
94. Leonard JP, LaCasce AS, Smith MR, et al. Selective CDK4/6 inhibition with tumor responses by PD0332991 in patients with mantle cell lymphoma. *Blood*. 2012;119(20):4597-4607. doi:[10.1182/blood-2011-10-388298](https://doi.org/10.1182/blood-2011-10-388298)
 95. Jilg CA, Drendel V, Rischke HC, et al. Detection rate of 18F-choline PET/CT and 68Ga-PSMA-HBED-CC PET/CT for prostate cancer lymph node metastases with direct link from PET to histopathology: dependence on the size of tumor deposits in lymph nodes. *J Nucl Med*. 2019;60(7):971-977. doi:[10.2967/jnumed.118.220541](https://doi.org/10.2967/jnumed.118.220541)
 96. Witkowska-Patena E, Giżewska A, Dziuk M, Miśko J, Budzyńska A, Wałęcka-Mazur A. Head-to-head comparison of 18F-prostate-specific membrane antigen-1007 and 18F-fluorocholine PET/CT in biochemically relapsed prostate cancer. *Clin Nucl Med*. 2019;44(12):e629-e633. doi:[10.1097/rln.0000000000002794](https://doi.org/10.1097/rln.0000000000002794)
 97. Ferda J, Ferdová E, Baxa J, Finek J, Topolčan O. 18F-fluorocholine PET/MRI in restaging of prostatic carcinoma in relation to PSA level and detection of active disease. *Anticancer Res*. 2018;38(7):4139-4143. doi:[10.21873/anticancer.12705](https://doi.org/10.21873/anticancer.12705)
 98. Giovacchini G, Guglielmo P, Mapelli P, et al. 11C-choline PET/CT predicts survival in prostate cancer patients with PSA <1 ng/ml. *Eur J Nucl Med Mol Imaging*. 2019;46(4):921-929. doi:[10.1007/s00259-018-4253-3](https://doi.org/10.1007/s00259-018-4253-3)
 99. Olivier P, Giraudet AL, Skanjeti A, et al. Phase III study of 18F-PSMA-1007 versus 18F-fluorocholine PET/CT for localization of prostate cancer biochemical recurrence: a prospective, randomized, crossover multicenter study. *J Nucl Med*. 2023;64(4):579-585. doi:[10.2967/jnumed.122.264743](https://doi.org/10.2967/jnumed.122.264743)
 100. Panagiotidis E, Fragkiadaki V, Papathanasiou N, et al. Comparison of 18F-PSMA-1007 and 18F-choline PET/CT in prostate cancer patients with biochemical recurrence: a phase 3, prospective, multicenter, randomized study. *Nucl Med Commun*. 2023;44(12):1126-1134. doi:[10.1097/mnm.0000000000001770](https://doi.org/10.1097/mnm.0000000000001770)
 101. Chalaye J, Costentin CE, Luciani A, et al. Positron emission tomography/computed tomography with 18F-fluorocholine improve tumor staging and treatment allocation in patients with hepatocellular carcinoma. *J Hepatol*. 2018;69(2):336-344. doi:[10.1016/j.jhep.2018.02.018](https://doi.org/10.1016/j.jhep.2018.02.018)
 102. Wallace MC, Sek K, Francis RJ, et al. Baseline and post-treatment 18F-fluorocholine PET/CT predicts outcomes in hepatocellular carcinoma following locoregional therapy. *Dig Dis Sci*. 2020;65(2):647-657. doi:[10.1007/s10620-019-05781-6](https://doi.org/10.1007/s10620-019-05781-6)
 103. Dunet V, Rossier C, Buck A, Stupp R, Prior JO. Performance of 18F-fluoro-ethyl-tyrosine (18F-FET) PET for the differential diagnosis of primary brain tumor: a systematic review and metaanalysis. *J Nucl Med*. 2012;53(2):207-214. doi:[10.2967/jnumed.111.096859](https://doi.org/10.2967/jnumed.111.096859)
 104. Singnurkar A, Poon R, Detsky J. 18F-FET-PET imaging in high-grade gliomas and brain metastases: a systematic review and meta-analysis. *J Neurooncol*. 2023;161(1):1-12. doi:[10.1007/s11060-022-04201-6](https://doi.org/10.1007/s11060-022-04201-6)
 105. Wester HJ, Herz M, Weber W, et al. Synthesis and radiopharmacology of O-(2-[18F]fluoroethyl)-L-tyrosine for tumor imaging. *J Nucl Med*. 1999;40(1):205-212.
 106. Wirsching HG, Roelcke U, Weller J, et al. MRI and 18FET-PET predict survival benefit from bevacizumab plus radiotherapy in patients with isocitrate dehydrogenase wild-type glioblastoma: results from the randomized ARTE trial. *Clin Cancer Res*. 2021;27(1):179-188. doi:[10.1158/1078-0432.ccr-20-2096](https://doi.org/10.1158/1078-0432.ccr-20-2096)
 107. Weller J, Unterrainer M, Sonderer M, et al. Patterns of intersectional tumor volumes in T2-weighted MRI and [18F]FET PET in adult glioma: a prospective, observational study. *Sci Rep*. 2024;14(1):23071. doi:[10.1038/s41598-024-73681-5](https://doi.org/10.1038/s41598-024-73681-5)
 108. Hayes AR, Jayamanne D, Hsiao E, et al. Utilizing 18F-fluoroethyltyrosine (FET) positron emission tomography (PET) to define suspected nonenhancing tumor for radiation therapy planning of glioblastoma. *Pract Radiat Oncol*. 2018;8(4):230-238. doi:[10.1016/j.prro.2018.01.006](https://doi.org/10.1016/j.prro.2018.01.006)
 109. Pafundi DH, Laack NN, Youland RS, et al. Biopsy validation of 18F-DOPA PET and biodistribution in gliomas for neurosurgical planning and radiotherapy target delineation: results of a prospective pilot study. *Neuro Oncol*. 2013;15(8):1058-1067. doi:[10.1093/neuonc/not002](https://doi.org/10.1093/neuonc/not002)
 110. Wollring MM, Werner JM, Ceccon G, et al. Clinical applications and prospects of PET imaging in patients with IDH-mutant gliomas. *J Neurooncol*. 2023;162(3):481-488. doi:[10.1007/s11060-022-04218-x](https://doi.org/10.1007/s11060-022-04218-x)
 111. Galldiks N, Lohmann P, Fink GR, Langen KJ. Amino acid PET in neurooncology. *J Nucl Med*. 2023;64(5):693-700. doi:[10.2967/jnumed.122.264859](https://doi.org/10.2967/jnumed.122.264859)
 112. Galldiks N, Lohmann P, Friedrich M, et al. PET imaging of gliomas: status quo and quo vadis? *Neuro Oncol*. 2024;26(suppl 9):S185-S198. doi:[10.1093/neuonc/noae078](https://doi.org/10.1093/neuonc/noae078)
 113. Timmers HJLM, Chen CC, Carrasquillo JA, et al. Comparison of 18F-fluoro-L-DOPA, 18F-fluoro-deoxyglucose, and 18F-fluorodopamine PET and 123I-MIBG scintigraphy in the localization of pheochromocytoma and paraganglioma. *J Clin Endocrinol Metab*. 2009;94(12):4757-4767. doi:[10.1210/jc.2009-1248](https://doi.org/10.1210/jc.2009-1248)
 114. Taieb D, Jha A, Guerin C, et al. 18F-FDOPA PET/CT imaging of MAX-related pheochromocytoma. *J Clin Endocrinol Metab*. 2018;103(4):1574-1582. doi:[10.1210/jc.2017-02324](https://doi.org/10.1210/jc.2017-02324)
 115. Treglia G, Cocciolillo F, de Waure C, et al. Diagnostic performance of 18F-dihydroxyphenylalanine positron emission tomography in patients with paraganglioma: a meta-analysis. *Eur J Nucl Med Mol Imaging*. 2012;39(7):1144-1153. doi:[10.1007/s00259-012-2087-y](https://doi.org/10.1007/s00259-012-2087-y)
 116. Zhao J, Liu K, Yu H, Ren Y, Yang J. Diagnostic performance of [18F] FDOPA PET/CT and other tracers in pheochromocytoma: a meta-analysis. *Acad Radiol*. 2025;32(2):734-742. doi:[10.1016/j.acra.2024.08.060](https://doi.org/10.1016/j.acra.2024.08.060)
 117. Jani AB, Schreiber E, Goyal S, et al. 18F-fluciclovine-PET/CT imaging versus conventional imaging alone to guide post-prostatectomy salvage radiotherapy for prostate cancer (EMPIRE-1): a single centre, open-label, phase 2/3 randomised controlled trial. *Lancet*. 2021;397(10288):1895-1904. doi:[10.1016/s0140-6736\(21\)00581-x](https://doi.org/10.1016/s0140-6736(21)00581-x)
 118. Yang L, Cheng L, Xu Y, et al. PET imaging of fibroblast activation protein in various cancers using [18F]AIF-NOTA-FAPI-04: comparison with 18F-FDG in a single-center, prospective study. *Acad Radiol*. 2024;31(10):4107-4118. doi:[10.1016/j.acra.2024.04.017](https://doi.org/10.1016/j.acra.2024.04.017)
 119. Cheng K, Wang S, Liu T, et al. PET imaging of CXCR4 expression using [18F]AIF-NOTA-QHY-04 for hematologic malignancy and solid tumors. *Theranostics*. 2024;14(16):6337-6349. doi:[10.7150/thno.99025](https://doi.org/10.7150/thno.99025)
 120. Boss M, Eriksson O, Mikkola K, et al. Improved localization of insulinomas using 68Ga-NODAGA-exendin-4 PET/CT. *J Nucl Med*. 2024;65(12):1959-1964. doi:[10.2967/jnumed.124.268158](https://doi.org/10.2967/jnumed.124.268158)
 121. Chernov V, Rybina A, Zelchan R, et al. Phase I trial of [99mTc]Tc-maSSS-PEG2-RM26, a bombesin analogue antagonistic to gastrin-releasing peptide receptors (GRPRs), for SPECT imaging of GRPR expression in malignant tumors. *Cancers (Basel)*. 2023;15(6):1631. doi:[10.3390/cancers15061631](https://doi.org/10.3390/cancers15061631)
 122. Manafi-Farid R, Ataenia B, Ranjbar S, et al. ImmunoPET: antibody-based PET imaging in solid tumors. *Front Med (Lausanne)*. 2022;9:916693. doi:[10.3389/fmed.2022.916693](https://doi.org/10.3389/fmed.2022.916693)
 123. Xu J, Chen H, Rogers BE, Katzenellenbogen JA, Zhou D. Solid phase radiosynthesis of an olaparib derivative using 4-[18F] fluoro-benzoic acid and in vivo evaluation in breast and prostate cancer xenograft models for PARP-1 expression. *Nucl Med Biol*. 2022;114-115:65-70. doi:[10.1016/j.nucmedbio.2022.09.002](https://doi.org/10.1016/j.nucmedbio.2022.09.002)

124. Perez RC, Kim D, Maxwell AWP, Camacho JC. Functional imaging of hypoxia: PET and MRI. *Cancers (Basel)*. 2023;15(13):3336. doi:[10.3390/cancers15133336](https://doi.org/10.3390/cancers15133336)
125. Liu Y, Pan J, Jing F, et al. Comparison of 68Ga-FAPI-04 and 18F-FDG PET/CT in diagnosing ovarian cancer. *Abdom Radiol (NY)*. 2024;49(12):4531-4542. doi:[10.1007/s00261-024-04469-4](https://doi.org/10.1007/s00261-024-04469-4)
126. Zhang J, Jiang S, Li M, et al. Head-to-head comparison of 18F-FAPI and 18F-FDG PET/CT in staging and therapeutic management of hepatocellular carcinoma. *Cancer Imaging*. 2023;23(1):106. doi:[10.1186/s40644-023-00626-y](https://doi.org/10.1186/s40644-023-00626-y)
127. Metzger G, Bayerl C, Rogasch JM, et al. 68Ga-labeled fibroblast activation protein inhibitor (FAPI) PET/CT for locally advanced or recurrent pancreatic cancer staging and restaging after chemoradiotherapy. *Theranostics*. 2024;14(11):4184-4197. doi:[10.7150/thno.95329](https://doi.org/10.7150/thno.95329)
128. Mayerhoefer ME, Raderer M, Lamm W, et al. CXCR4 PET imaging of mantle cell lymphoma using [68Ga]pentixafor: comparison with [18F]FDG-PET. *Theranostics*. 2021;11(2):567-578. doi:[10.7150/thno.48620](https://doi.org/10.7150/thno.48620)
129. Liu M, Chen X, Ding H, et al. Comparison of [18F]FDG and [68Ga]pentixafor PET/CT in nasopharyngeal carcinoma. *Mol Imaging Biol*. 2024;26(4):658-667. doi:[10.1007/s11307-024-01913-1](https://doi.org/10.1007/s11307-024-01913-1)
130. Welz S, Paulsen F, Pfannenberger C, et al. Dose escalation to hypoxic subvolumes in head and neck cancer: a randomized phase II study using dynamic [18F]FMISO PET/CT. *Radiother Oncol*. 2022;171:30-36. doi:[10.1016/j.radonc.2022.03.021](https://doi.org/10.1016/j.radonc.2022.03.021)
131. Vera P, Mihailescu SD, Lequesne J, et al. Radiotherapy boost in patients with hypoxic lesions identified by 18F-FMISO PET/CT in non-small-cell lung carcinoma: can we expect a better survival outcome without toxicity? [RTEP5 long-term follow-up]. *Eur J Nucl Med Mol Imaging*. 2019;46(7):1448-1456. doi:[10.1007/s00259-019-04285-9](https://doi.org/10.1007/s00259-019-04285-9)
132. Linders DGJ, Deken MM, van Dam MA, et al. 89Zr-trastuzumab PET/CT imaging of HER2-positive breast cancer for predicting pathological complete response after neoadjuvant systemic therapy: a feasibility study. *Cancers (Basel)*. 2023;15(20):4980. doi:[10.3390/cancers15204980](https://doi.org/10.3390/cancers15204980)
133. Wang Y, Wang C, Huang M, et al. Pilot study of a novel nanobody ⁶⁸Ga-NODAGA-SNA006 for instant PET imaging of CD8+ T cells. *Eur J Nucl Med Mol Imaging*. 2022;49(13):4394-4405. doi:[10.1007/s00259-022-05903-9](https://doi.org/10.1007/s00259-022-05903-9)
134. Wang J, Seo JW, Kare AJ, et al. Spatial transcriptomic analysis drives PET imaging of tight junction protein expression in pancreatic cancer theranostics. *Nat Commun*. 2024;15(1):10751. doi:[10.1038/s41467-024-54761-6](https://doi.org/10.1038/s41467-024-54761-6)
135. Lewis MR, Schaedler AW, Ho KV, et al. Evaluation of a bimodal, matched pair theranostic agent targeting prostate-specific membrane antigen. *Nucl Med Biol*. 2024;136-137:108938. doi:[10.1016/j.nucmedbio.2024.108938](https://doi.org/10.1016/j.nucmedbio.2024.108938)

How to cite this article: Juweid ME, Al-Qasem SF, Khuri FR, et al. Beyond fluorodeoxyglucose: molecular imaging of cancer in precision medicine. *CA Cancer J Clin*. 2025;75(3):226-242. doi:[10.3322/caac.70007](https://doi.org/10.3322/caac.70007)